In vitro and in vivo activity of Manuka honey against the NDM-1 producing Klebsiella

pneumoniae ST11

Qamar MU*,^{1,2}, Saleem S¹, Toleman MA³, Saqalein M², Waseem M³, Nisar MA², Khurshid M^{2,4}, Taj Z² & Jahan S**,⁵

¹Department of Microbiology, University of Health Sciences, Lahore, Pakistan
² Department of Microbiology, Faculty of Life Sciences, Government College University Faisalabad, Pakistan
³School of Medicine & Infectious Disease, University Hospital of Wales, Heath Park, Cardiff University, Cardiff, United Kingdom
⁴College of Allied Health Professionals, Directorate of Medical Sciences, Government College University, Faisalabad, Pakistan
⁵Department of Immunology, University of Health Sciences, Lahore, Pakistan
*Author for correspondence: Tel: +923013054705; <u>musmanqamar@gcuf.edu.pk</u>, <u>usman9785@gmail.com</u>
** Author for correspondence: Tel.: +92 30 0508 1072; shahjahan@uhs.edu.pk

Abstract

Aim: To determine the therapeutic potential of Manuka honey against NDM-1 producing *K. pneumoniae* ST11 *in vitro* and *in vivo*. **Materials and Methods:** Carbapenamases and MBLs producing *K. pneumoniae* ST11 isolated from blood culture was confirmed by Vitek 2, MALDI-TOF, MLST and MIC (μ g/mL) was performed by Vitek 2 system. Genetic analysis of *bla*_{NDM-1} was done by PCR, PFGE and DNA hybridization. *In vitro* and *in vivo* efficacy of Manuka honey was performed by microbroth dilution assay and *BALB/c* mice respectively. **Results:** *K. penumoniae* ST11 displayed resistance to commonly used antibiotics. *bla*_{NDM-1} was located on 150kb of plasmids. MIC and MBC of Manuka honey was 30% (v/v) and substantial reduction of bacterial mean log value (>1log) was observed in mouse model. Histological analysis of mice liver and kidneys demonstrated mild to moderate inflammation. **Conclusion:** Manuka honey can be used as alternate therapeutic approach for the management of NDM producing pathogens.

Key Words: Klebsiella pneumoniae, MLST, NDM, Manuka honey, BALB/c

Introduction

New Delhi Metallo-β-lactamase (NDM) is an emerging type of carbapenamase belongs to the B1 super family of metallo-β-lactamases (MBLs) are rapidly spreading globally [1]. NDM was first identified from Escherichia coli and Klebsiella pneumoniae isolated from a Swedish patient who had been hospitalized and sought medical care in New Delhi, India [2]. NDM producing pathogens confer resistance against a wide range of antibiotics including aminoglycosides, quinolones, monobactam and most notably β-lactam drugs including carbapenems; considering last resort to treat extensively drug resistant (XDR) pathogens [3]. NDM producing bacteria are responsible for high rate of mortality in our clinical settings. Previously, we reported that 4/9 pediatrics who had been hospitalized in Islamabad, Pakistan died due to NDM producing bacteria [4]. Recently, another study revealed that 57% and 60% adult and neonatal patients died respectively in Karachi, Pakistan and the chief pathogen was NDM-1 positive K. penumoniae [5]. NDM producing pathogens confer resistance against a wide range of antibiotics including aminoglycosides, quinolones, monobactam and most notably β -lactam drugs including carbapenems; considering last resort to treat extensively drug resistant (XDR) pathogens and no or few treatment options available [3]. Therefore, therapeutic management of NDM producing bacteria is becoming a big challenge worldwide. Over the century, there is a huge production and development of synthetic drugs to improve the health care problems however, many countries still rely on their traditional medicine like honey as a primary care [6].

Manuka honey is one the widely used medicinal honey for wound dressing worldwide. Its antibacterial activity is mainly due to the presence of methylglyoxal (MGO) compound apart from acidic pH, high osmotic pressure, immune stimulant and the presence of trace elements [7]. Hence, Manuka honey is promising for the extensive cell lysis of bacteria and it is hard to believe that bacteria produce resistance against its multi-directional effects because it contains a combination of different compounds that may act synergistically to overcome antibacterial resistance. Previously, there are several *in vitro* studies have been

reported in different regions on the antibacterial nature of Manuka honey against multi-drug resistant (MDR) pathogens [8-10]. In our previous study, we produced septicemia in *BALB/c* model following the methicillin resistant *Staphylococcus aureus* (MRSA) infection and treat them with Manuka honey intravenously (data not published). All the mice were recuperated, and no mice mortality were noticed [11]. As per our knowledge, there is no data available on the efficacy of Manuka honey against the NDM producing pathogens in mouse model.

Therefore, this study aimed to determine *in vitro* and *in vivo* activity of Manuka honey against the NDM-1 producing *K. pneumoniae* sequence type (ST) 11.

Materials and Methods

Identification and confirmation of bacterial strain

Klebsiella pneumoniae isolated from blood culture was collected from a tertiary care hospital Lahore. Bacterial isolate was sub-cultured on blood, MacConkey and UTI CHROMagar[™] and plates were incubated at 37°C overnight. Preliminary identification was done based on colony morphology and cultural characteristics. Biochemical identification was done by utilizing 64 different biochemical tests on VITEK[®] 2 system (bioMérieux, France) using GN ID cards and peptide base bacterial confirmation was done by matrix assisted lase desorption ionization time of flight (MALDI-TOF) (Bruker Daltonics, Germany).

Sequencing typing (ST) of K. pneumoniae

Multilocus sequence typing (MLST) of *K. pneumoniae* was done by amplifying seven housekeeping genes including, *rpoB* (beta-subunit of RNA polymerase), *gapA* (glyceraldehyde-3-phosphate dehydrogenase), *mdh* (malate dehydrogenase), *pgi* (phosphoglucose isomerase), *phoE* (phosphorene E), *infB* (translation ignition factor 2), *tonB* (periplasmic energy transducer) by multiplex PCR as describe earlier [12]. PCR products were visualized on ethidium bromide stained agarose gel and product sizes were compared with ladder. Amplicons were extracted from gel using commercially available QIAquick Gel

extraction kit (QIAGEN, Germany) and sequenced by Eurofins Scientific Company, UK. After sequencing, data of seven genes were analyzed using Institute Pasteur MLST *K. penumoniae* database [13].

Antimicrobial susceptibility testing

MIC (μg/mL) of the *K. penumoniae* was performed using AST-XN 05 cards in VITEK[®]2 compact instrument (bioMerieux, France) against 18 different antibiotics including Ampicillin/Sulbactam, Ticarcillin/Clavulanic Acid, Piperacillin, Cefuroxime, Cefuroxime axetil, Cefixime, Ceftriaxone, Cefepime, Aztreonam, Meropenem, Levofloxacin, Moxifloxacin, Minocycline, Tetracycline, Tigecycline, Chloramphenicol, Colistin and Trimethoprim. Results were interpreted as per Clinical Laboratory Standard Institute (CLSI) 2015 guidelines [14]. MIC (μg/mL) is the lowest concentration of an antibiotic that inhibits the growth of bacteria.

Phenotypic detection of carbapenamases

Carbapenamase detection was done using Modified Hodge's test (MHT) as per CLSI 2015 guidelines. Briefly, 0.5McFarland *E. coli* (ATCC 25922) lawned on Mueller Hinton agar (MHA) plate. A meropenem (10 μ g) disc was placed centrally and test organism, positive and negative control were streaked from edge of the disc to the edge of the MHA plate. Carbapenamases positive bacteria permit the meropenem sensitive *E. coli* (ATCC 25922) to grow against the meropenem disc which lead to a cloverleaf like indentation [14].

Phenotypic detection of Metallo-β-lactamases (MBLs)

MBLs detection was done by double disc synergy method. In short, MBLs belong to the class B of β -lactamases which require Zn⁺² as a cofactor for their enzymatic activity. Their functional activity can be lost by treating them with a chelating agent such as ethylene diamine tetra acetic acid (EDTA). Briefly, 0.5McFraland bacterial suspension was lawned on the MHA plate. Two meropenem (10µg) and two ertapenem (10µg) discs were placed and 0.5M EDTA solution was added on one meropenem and ertapenem disc. Bacteria was MBLs

producer if the EDTA discs showed >5mm zone of inhibition as compare to non EDTA discs [15].

Molecular identification of *bla*_{NDM-1}

Bacterial DNA extracted by commercially available bacterial genomic DNA kit TIANamp (China). identified using specific primers: NDM-F 5'*bla*_{NDM} was ATGGAATTGCCCAATATTATGCAC-3' and NDM-R 5'-TCAGCGCAGCTTGTCGGC-3' using following conditions; initial denaturation: 95°C for 1 min, secondary denaturation: 95°C for 45 sec, annealing: 58°C for 45 sec, primary extension: 72°C for 1 min and final extension: 72°C for 5min and ∞ at 4°C. Amplicon was separated on ethidium bromide stained agarose gel using horizontal electrophoresis and product size was compared with DNA ladder.

Sequencing

Furthermore, *bla*_{NDM} was re-amplified by employing another set of primers (NDMV-F 5'-TGGCTTTTGAAACTGTCGCACC-3' and NDMV-R 5'-CTGTCACATCGAAATCGCGCGA-3'). These primers were designed upstream and downstream of the gene to ensure the entire gene was sequenced. DNA sequence was analyzed by Geneious software [16] and aligned sequence was submitted to GenBank using BankIt software [17] for accession number allotment.

Plasmid characterization

Diversity of plasmids and bla_{NDM-1} location was done by S1 nuclease pulse field gel electrophoresis (PFGE) and DNA hybridization respectively as described previously [18].

Agar well diffusion assay

Manuka honey was purchased from ManukaPharm[®], Leicestershire, UK with +20 Unique Manuka Factor (+20UMF) which contained approximately 800mg/kg MGO [19]. MGO is an active component of the Manuka honey which is formed by nectar derived dihydroxyacetone during ripening. Antibacterial activity of undiluted Manuka honey (+20UMF) was performed by agar well diffusion assay against NDM-1 positive *K. pneumoniae*, adopted from punch

plate assay. In short, 0.5McFarland bacterial suspension was inoculated on MHA plate and sterile 6mm cork borer used to make wells on each plate. Subsequently, 120µL undiluted Manuka honey was poured in each well and plates were incubated at 37°C overnight. Zone of inhibition (mm) was measured by Vernier caliber. The assay was performed in triplicate [20].

Minimum inhibitory concentration (MIC) of Manuka honey

Microbroth dilution assay was used to determine the MIC (%v/v) and minimum bactericidal concentration (MBC %v/v) of the Manuka honey [21]. Two to three isolated colonies were mixed in 20mL of double strength Lysogeny broth (LB) medium in 50mL of falcon tube and incubated at 37°C overnight. Bacterial suspension was diluted to achieve 0.5Mcfarland at OD of 0.07 at 600nm spectrophotometrically. Bacterial suspension was further diluted 1:100 with double strength LB broth to achieve a final concentration of 1x 10⁵ CFU/mL. Briefly, serial dilutions of Manuka honey (5%, 10%, 15%, 20%, 25%, 30%, 35%, 40%, 45% and 50%) were prepared in sterile distilled deionized water and 100µL of each honey dilution was added in 96-wells, flat bottom micro titer plates (Thermo Fisher Scientific, UK). Subsequently, 100µL of LB broth and positive control wells contained LB medium inoculated with bacteria suspension. Microtiter plate was incubated at 37°C overnight at shaking incubator (Max^{QTM} Mini 4450) at 3g. MIC was calculated by comparing each well with negative and positive control wells. All the procedure was performed in triplicate.

Minimum bactericidal concentration (MBC) determination

MBC is defined as first dilution with no growth on agar plate. A 10µL sample was taken from the no visible growth wells of microtiter plate and was inoculated on the nutrient agar plates (Oxoid, UK) and aerobically incubated at 37°C for 24 hours. Plates were examined for cell viability. Any colonies that developed were scored as bacterial growth and no bacterial growth. All the procedures repeated in triplicate.

Animals and experimental groups:

Before staring the clinical experiment, permission was taken by the Ethical Review Committee for Medical and Biomedical Research, University of Health Sciences, Lahore, Pakistan.

BALB/c mice between the ages of 12-14 weeks, weighing 30-35 grams were used from the Animal Facility, University of Health Sciences, Lahore, Pakistan. All the mice kept in cages containing sawdust and wood shavings as litter material. Animal room temperature was maintained at 25±2°C and provided with 12 hours light and dark cycles. They were given 14 days adaptation period and during this interval they were screened for any infections or abnormalities. They were kept on standard balance diet for rodents and fresh potable water *ad libitum* [22].

Experimental work for in vivo activity of Manuka honey

Mice were divided into five different experimental groups; A (negative control, non-infected mice), B (positive control, infected mice), C (infected mice treated with 20% Manuka honey), D (infected mice treated with 30% Manuka honey) and E (infected mice treated with tigecycline) and each group comprised of eight mice. Mice of Groups B, C, D and E were challenged with 100μ L of 1×10^5 CFU of NDM-1 *K. pneumoniae* ST11 strain through lateral tail vein to produce systemic infection [23] and observed for any clinical signs and symptoms. However, Group B mice were not treated with any therapeutic agent and blood culture was performed to establish the bacteremia in BACTEC 9120 (Becton Dickinson Diagnostic Instrument System, Spark, Md) instrument. After 3 hours post infection, mice of Group C and D were treated with 200µL of 20% and 30% (v/v) Manuka honey through lateral tail vein respectively with an interval of 12 hours for next two weeks [11]. Blood culture was performed on 7th and 15th day post treatment for bacterial count (CFU). However, mice of Group E administered 5mg/kg intravenous injection of tigecycline (Pfizer, Laboratories, USA) twice a day after 3 hours post infection and treated for seven days [24] and blood culture was performed on seven days for CFU.

Blood culture and bacterial count

Blood (0.1mL) was drawn from the lateral tail vein of each mice using aseptic technique. Blood was immediately inoculated into blood culture bottle (BD Peds plus/F) and processed in BACTEC 9120 (Becton Dickinson Diagnostic Instrument System, Spark, Md). Positive specimens were sub-cultured on blood agar and incubated at 37°C overnight. *K. pneumoniae* was re-identified using VITEK 2 system (BioMerieux, France). Bacteria (CFU) were calculated by Miles and Misra method.

Histological analysis

All the experimental mice (Group C and D) and control mice (Group A) were anesthetized and sacrificed according to standard operating procedures. Mice kidneys, liver and spleen were surgically removed and fixed in 10% formaldehyde, embedded in paraffin wax and stained with hematoxylin and eosin (H/E). Microscopic analysis was performed by the qualified histopathologist and reports were interpreted by scoring as mild, moderate and sever.

Statistical Analysis

All statistical analysis was done using statistical package for social sciences (SPSS) software (version 22). Numerical data were determined using mean \pm SD. One-way ANOVA was applied to determine the mean differences (bacterial count) among the groups. Tukey test and Chi-square/ Fishers test were used to compare the categorical data among groups. *P* value \leq 0.05 will be considered as significant.

Results

Molecular characterization and identification:

NDM-1 producing *Klebsiella pneumoniae spp pneumoniae* which belongs to the ST11 was confirmed after multi sequence alignment (Accession no. KY446367) and MLST analysis respectively. Moreover, plasmid characterization revealed that isolate contained five different sizes of plasmids (~80, 100, 150, 200 and 270 kb) and *bla*_{NDM} was located on 150kb and 270kb of plasmids. Furthermore, *K. pneumoniae* was also capable to produce carbapenamase and MBLs (Figure 1 and 2).

Antibiogram profiling:

MIC (μ g/mL) of the *K. pneumoniae* displayed 100% resistance against β -lactam antibiotics and β -lactam inhibitors however, minocycline (8μ g/mL) and trimethoprim (8μ g/mL) exhibited intermediate resistance, while most effective drugs were colistin and tigecycline ($\leq 0.5\mu$ g/mL) (Table 1).

In vitro efficacy of Manuka honey:

Concentrated Manuka honey displayed limited antibacterial activity with an average zone of inhibition of $9mm\pm 0.0$ SD by agar well diffusion assay (Figure 3). However, *K. pneumoniae* was inhibited and killed at 30% v/v of Manuka honey by microbroth dilution assay.

In vivo activity of Manuka honey:

In general, mice of Group A (negative control) remained clinically healthy during the whole span of trial. However, after the bacterial inoculation, all the mice of Group B, C, D and E developed severity of clinical signs and symptoms of infection including lack of alertness, lack of movement, piloerection, conjunctival injection/mucky eyes and hunched backs. Following the treatment with antibiotic, all the mice of Group E were fully recovered after one week with no apparent clinical symptoms while substantial clinical improvement was observed in the mice of Group C and D post-treatment with 20% and 30% Manuka honey respectively. Furthermore, no mice mortality occurred during the clinical trial.

Mean log value for Group B (positive control) animals was 2.744 after one week of infection that was increased to 3.238 during the second week. However, mean log value for Group C (treated with 20% Manuka honey) mice was 1.829 after 7 days that was reduced to 1.035 at the end of second week. Similar trends were observed in Group D (treated with 30% Manuka honey) mice in which mean log value was substantially decreased from 1.624 to 0.610 in first and second week respectively (Figure 4). One-way ANOVA indicated statistically significant differences among treatment groups (F=74.326, *P*- <0.0001) and effects of interaction between treatment and mean duration period (F=8.614, *P*- <0.0001) which suggested that continuous treatment for extended period had negative effect on mean CFU count. However,

no significant effect was observed on treatment period alone. Tukey (HSD) test showed significant differences among different mice groups. They were statistically highly significant (P- <0.0001) when compared to positive control (Group B). Similarly, CFU count from mice Group E (treated with antibiotic) was also statistically highly significant (P- <0.0001) when compared with Group B, C and D. However, no statistical difference was observed between mice Group C and D (P- 0.384).

Histopathological analysis of Manuka honey treated groups:

Liver of Group C and D mice

The liver cells of the Group A (negative control) animals had normal histological morphology however, hepatocytes of the Group C and D mice harboring lobules and trabeculae having round centrally placed nuclei and moderate amount of eosinophilic granular cytoplasm. While, moderate number of inflammatory cells infiltrated lobules especially around central vein which are predominantly composed of lymphocytes and few neutrophils. Moreover, few sinusoids were dilated along with lymphoid aggregates and focal areas of spotty necrosis were also evident. However, no portal tracts were seen (Figure 5). Overall, no distinctive cytological changes in liver cells of Group C and D mice were observed.

Kidney of Group C and D mice:

Renal cells of the control mice exhibited normal histology profile however, H/E section of the Group C and D mice revealed that interstitium showed mild infiltration of inflammatory cell including lymphocytes and few neutrophils. Furthermore, normal renal parenchyma composed of glomeruli and tubules while few glomeruli were sclerosed. Surrounding tubules were lined by cuboidal epithelial cells having regular nuclei and granular eosinophilic cytoplasm. In general, both the mice Groups displayed benign renal tissue with non-specific inflammation (Figure 6).

Spleen of Group C and D mice

The spleen cells of the control group exhibited normal cellular morphology. Although, spleen of the Group C and D mice presented numerous scattered multinucleated giant cells, bizarre cells and increased mitotic activity. Areas of hemorrhage and sheets of lymphocytes were also noticed (Figure 7).

Discussion

Rapid dissemination of NDM producing pathogens is becoming a big challenge worldwide. subcontinent is the main reservoir for NDM-1 Although Indian producing Enterobacteriaceae but several cases also reported from the Balkan State. NDM gene is mainly located on plasmids and easily transferable among bacterial population. In present study, we characterized NDM-1 producing K. pneumoniae which belongs to the ST11. Similar findings have been documented from different regions including India, UK and Sweden [25, 26], USA [27] and Poland [28]. However, as per our knowledge we are first time reporting NDM-1 positive K. pneumoniae ST11 in Pakistan. Spread of this clinical pathogen in our clinical setting is mainly due to the poor health care management, unhygienic practices, overcrowded wards and hospitals, cross contamination due to sharing beds and use of contaminated intravenous catheter [29]. Genetic characterization of the isolate revealed presence of bla_{NDM} on ~150kb and ~270kb plasmids. Previous studies from Bangladesh, India and UK documented the presence of *bla*_{NDM} on the transmissible plasmids ranging from 80kb to 500kb in *Enterobacteriaceae* family [3, 30]. MIC of the isolate depicted high resistance not only against β-lactam drugs but also other classes of antibiotics and most effective drugs were colistin and tigecycline. These findings are in accordance with our previous study on the spread of NDM-1 in pediatric patients in Pakistan [4]. Furthermore, studies from Pakistan, India and UK also reported almost similar findings and colistin was the drug of choice [3, 5, 31]. This resistance is directly linked to the irrational and broad spectrum use of antibiotics in our clinical settings, other important factors includes self-medication and free access to antibiotics at pharmacy corner [29].

According to previous studies, Manuka honey exhibited bacteriogenic activity against different MDR pathogens including ESBL producing *K. pneumoniae* (30%-40%v/v) [32], *P. aeruginosa* (12%v/v) [33] and *A. baumannii* (12.5%v/v) [34]. In current study, 30%v/v Manuka honey is sufficient to inhibit and kill NDM-1 producing *K. pneumoniae* ST11. In our knowledge, there is no data available on the antibacterial activity of honey against the NDM-

1 positive K. pneumoniae ST11 so far. In this study, we have analyzed the in vivo activity of Manuka honey against the NDM-1 positive K. pneumoniae strain (Figure 4). As per our knowledge, there is no data available on the intravenous use of Manuka honey in mouse model infected with NDM positive K. pneumoniae strain so far. However, one of our previous study documented the intravenous administration of Manuka honey completely recovered the MRSA infected mice with no mouse mortality [11]. Moreover, Al-Waili et al reported the intravenous inoculation of honey in sheep which presented a significant improvement in lipid profile, renal profile and other proteins [35]. Intravenous injection of Manuka honey lead to substantial reduction of bacterial load in a time dependent manner in present study. Overall, 20%v/v honey treatment resulted in ≥ 1 log reduction of the bacterial CFU, while 30%v/v caused 1-2 log bacteria reduction. In comparison to study conducted on MRSA infected mice [11], Manuka honey treatment was unable to fully recover bacteremia induced by K. pneumoniae may be attributed to its stringent nature. Surprisingly, histopathological studies revealed mild to moderated morphological changes in liver, kidneys and spleen after honey treatment. In contrary, a study from Pakistan depicted that high oral dose of Manuka honey to treat MRSA leads to severe histological changes of the kidney cells including focal tubular epithelial cell degeneration and coagulative necrosis [36]. As per our knowledge there is no data available on the histological effect of Manuka honey against NDM producing *K. pneumoniae* ST11 so far.

Conclusion

This study conclude that Manuka honey has a potential effect on the NDM-1 producing *K*. *pneumoniae* both *in vitro* and *in vivo*. Therefore, Manuka honey can be used as a substitute or in combination with antibiotics to treat the infections caused by such pathogens after several clinical trials.

Acknowledgement

We are highly thankful to Higher Education Commission (HEC), Pakistan for providing funding to accomplish the project under the grant number <u>20-3742/NRPU/R&D/HEC/14/430</u>.

Conflict of interest

There is no conflict of interest.

Isolat	SAM	PIP	СХМ	CXA	CFM	CRO	FEP	ATM	MEM	LEV	MXF	MNO	ТЕ	ТМР	С	TGC	CS
e	≤2 -	≤4 -	≤1 –	≤1 –	≤0.25	≤1 –	≤2 –	≤1 -	≤0.5 -	≤0.12-	≤0.25	≤1 -	≤1 -	≤0.5 -	≤2 -	≤0.5 -	≤0.5 -
	≥32	≥128	≥64	≥64	- ≥4	≥64	≥64	≥64	≥16	≥8	- ≥ 8	≥16	≥16	≥16	≥64	≥8	≥16
NDM-	≥32	≥128	≥64	≥64	≥4	≥64	≥64	≥64	≥16	≥8	≥8	8	≥16	8	4	≤0.5	≤0.5
1																	
produc																	
ing K.																	
pneum																	
oniae																	
ST11																	

Table 1: MIC (µg/mL) of NDM-1 producing <i>K. pneumoniae</i> ST11

SAM: Ampicillin/Sulbactam, PIP: Piperacillin, CXM: Cefuroxime, CXA: Cefuroxime Axetil, CFM: Cefixime, CRO: Ceftriaxone, FEP: Cefepime, ATM: Aztreonam, MEM: Meropenem, LEV: Levofloxacin, MXF: Moxifloxacin, MNO: Minocycline, TE: Tetracycline, TMP: Trimethoprim, C: Chloramphenicol, TGC: Tigecycline, CS: Colistin,

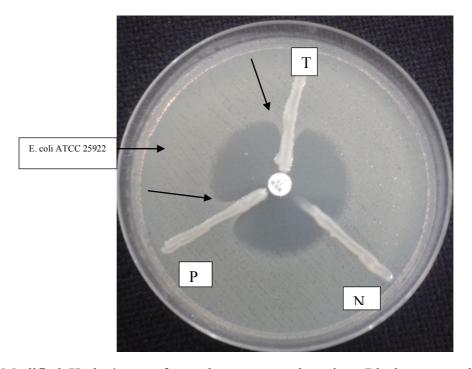

Figure 1: Modified Hodge's test for carbapenamase detection. Black arrows shows the cloverleaf like indetaion. T: test organism; P: positive control (known carbapenmase producing *K. pneumoniae*); N: negative control (*E. coli* ATCC 25922).

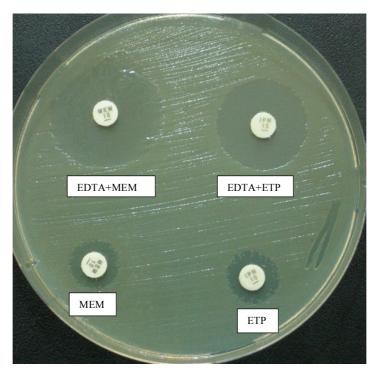

Figure 2: Double disc synergy method for MBLs detection. EDTA containing antibiotic discs shows >5mm zone of inhibition as compare to the non EDTA discs.

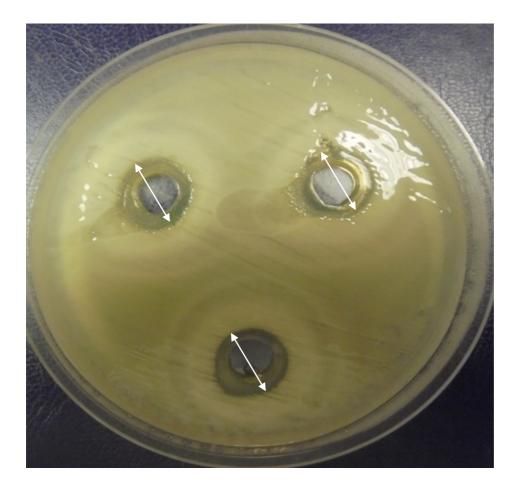

Figure 3: Agar well diffusion assay. White arrows indicate the zone of inhibition (mm) of Manuka honey against *K. pneumoniae* strain in triplicate.

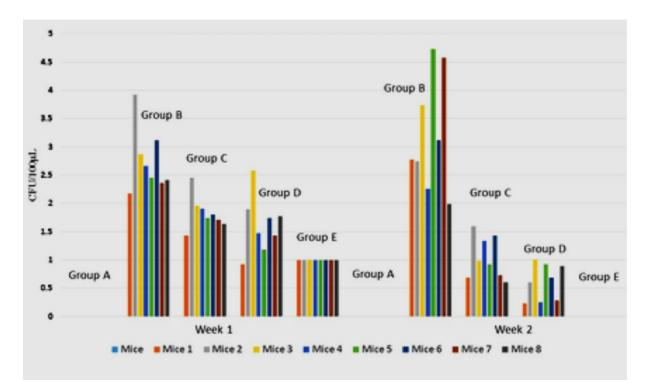

Figure 4 shows the first and second week of intravenous treatment of mice against different mice groups.

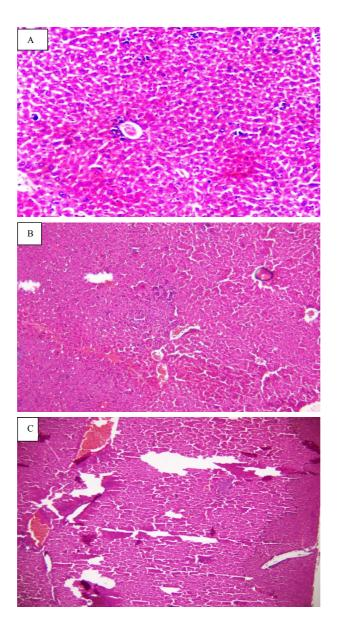

Figure 5: Histological analysis of mice hepatocytes; A: normal control, B: 20% Manuka honey; C: 30% Manuka honey (HPFx40).

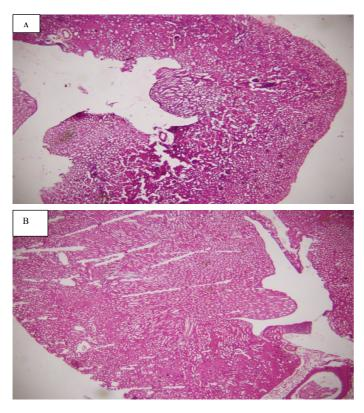

Figure 6: Histological examination of mice kidneys cells. A: 20% Manuka honey; B: 30% Manuka honey (HPFx40).

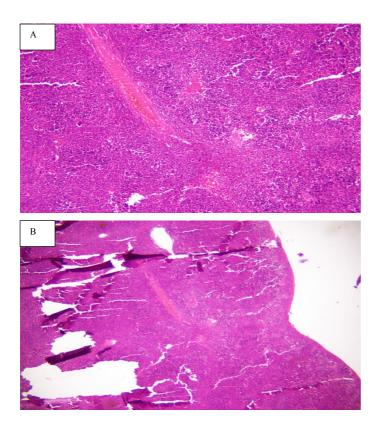

Figure 7: Histological results of mice spleen cells. A: 20% Manuka honey; B: 30% Manuka honey (HPFx40).

Summary points

- In developing countries, New Delhi metallo-β-lactamase producing *Klebsiella penumoniae* is a serious threat in public health sectors.
- These bacteria are difficult to treat due to the acquisition of *bla*_{NDM-1} which showed resistance against several antibiotics including carbapenems.
- Manuka honey is a medicinal honey widely used to treat MDR pathogens, hence, we first time used Manuka honey to treat such bugs *in vitro* as well *in vivo*.

Results:

- NDM-1 producing *K. pneumoniae* ST11 was confirmed and *bla*_{NDM-1} was located on 150kb and 270kb of plasmids.
- MIC (µg/mL) of the *K. pneumoniae* displayed 100% resistance to wide range of antibiotics including carbapenems and most effective drugs were tigecycline and colistin.
- In vitro, Manuka honey exhibited 9mm ±SD zone of inhibition while MIC (%v/v) and MBC (%v/v) was 30% against NDM-1 producing bug.
- *In vivo*, there was a substantial reduction of bacterial mean log (>1 log) following the two weeks of Manuka honey treatment while mild to moderate inflammation was observed in liver and spleen of the mice.

Conclusion:

The study determined that Manuka honey could be used as a therapeutic agent to treat NDM producing *K. pneumoniae* ST11 after several clinical trials *in vitro* and *in vivo*.

References:

Papers of special notes have been highlighted as: *of interest; ** of considerable interest

- 1. Khong W, Marimuthu K, Teo J *et al.* Tracking inter-institutional spread of NDM and identification of a novel NDM-positive plasmid, pSg1-NDM, using next-generation sequencing approaches. *J Antimicrob Chemother* 71(11), 3081-3089 (2016).
- 2. Yong D, Toleman MA, Giske CG *et al.* Characterization of a New Metallo-β-Lactamase Gene, bla(NDM-1), and a Novel Erythromycin Esterase Gene Carried on a Unique Genetic Structure in Klebsiella pneumoniae Sequence Type 14 from India. *Antimicrobial Agents and Chemotherapy* 53(12), 5046-5054 (2009).
- ** The authors have first identified the *bla*_{NDM} in the clinical isolates of *Escherchia coli* and *Klebsiella pneumoniae* from a Swedish patient who had been hospitalised in New Delhi, India. They characterised the gentic structre of the novel Erythromycin estrase gene and *bla*_{NDM-1}.
- 3. Kumarasamy KK, Toleman MA, Walsh TR *et al.* Emergence of a new antibiotic resistance mechanism in India, Pakistan, and the UK: a molecular, biological, and epidemiological study. *The Lancet Infectious Diseases* 10(9), 597-602 (2010).
- 4. Qamar M, Nahid F, Walsh T, Kamran R, Zahra R. Prevalence and clinical burden of NDM-1 positive infections in pediatric and neonatal patients in Pakistan. *Pediatr Infect Dis J* 34(4), 452-454 (2015).
- * The authors have determined the bla_{NDM-1} in Gram negative bacteria in pedriatics patients. NDM produing bacteria were extensively drug resistant that caused 4/9 deaths due to inappropriate therapy.
- 5. Khan E, Irfan S, Sultan B, Nasir A, Hasan R. Dissemination and spread of New Delhi Metallo-beta-lactamase-1 Superbugs in hospital settings. *JPMA*. *The Journal of the Pakistan Medical Association* 66(8), 999-1004 (2016).
- 6. Wachtel-Galor S, Benzie I. Herbal Medicine: An Introduction to Its History, Usage, Regulation, Current Trends, and Research Needs. In:
- 7. Carter DA, Blair SE, Cokcetin NN *et al.* Therapeutic Manuka Honey: No Longer So Alternative. *Frontiers in Microbiology* 7 569 (2016).
- 8. Roberts A, Maddocks S, Cooper R. Manuka honey is bactericidal against Pseudomonas aeruginosa and results in differential expression of oprF and algD. *Microbiology* 158(Pt 12), 3005-3013 (2012).
- * The authors have explained the bactericidal activity of Manuka honey against the Pseudomnas aeruginosa. The expression of algD increased 16 fold while the oprF expression decresead 10 fold following honey treatment.
- 9. Jenkins R, Cooper R. Improving Antibiotic Activity against Wound Pathogens with Manuka Honey In Vitro. *PLOS ONE* 7(9), e45600 (2012).
 - 23

- * The authors have expained the synergistic effect of Manuka honey with fifteen different antibiotics agianst MRSA and Pseudomonas aeruginosa. The results indicated that five antibiotics along with Manuka honey have better activity against the bacteria.
- 10. Cooper R. Honey in wound care: antibacterial properties. *GMS Krankenhaushygiene Interdisziplinar* 2(2), Doc51 (2007).
- 11. Saleem S. Efficacy of honey against MRSA systemic infections in mouse model. *Departmnet of Microbiology* PhD (2013).
- 12. Diancourt L, Passet V, Verhoef J, Grimont P, Brisse S. Multilocus sequence typing of Klebsiella pneumoniae nosocomial isolates. *J Clin Microbiol* 43(8), 4178-4182 (2005).
- 13. Institute Pasteur: Klebsiella pneumoniae MLST Database http://bigsdb.pasteur.fr/klebsiella/klebsiella.html
- Jean B. Patel, Franklin R. Cockerill, Patricia A. Bradford, George M. Eliopoulos, Janet A. Hindler, Jenkins SG. Performance Standards For Antimicrobial Susceptibility Testing; Twenty-Fifth Informational Supplement In: Institute CLSI (2015).
- 15. Anwar M, Ejaz H, Zafar A, Hamid H. Phenotypic Detection of Metallo-Beta-Lactamases in Carbapenem Resistant Acinetobacter baumannii Isolated from Pediatric Patients in Pakistan. *Journal of Pathogens* 2016 6 (2016).
- 16. Geneious software: <u>http://www.geneious.com</u>
- 17. GenBank BankIt: <u>https://www.ncbi.nlm.nih.gov/WebSub/?tool=barcode</u>
- 18. CDC: <u>https://www.cdc.gov/pulsenet/pdf/ecoli-shigella-salmonella-pfge-</u>protocol-508c.pdf
- 19. Wallace A, Eady S, Miles M *et al.* Demonstrating the safety of manuka honey UMF 20+in a human clinical trial with healthy individuals. *The British journal of nutrition* 103(7), 1023-1028 (2010).
- ** The authors have explained the safety of Manuka honey in healthy individuals. The results indicated no alteration in the IgE level and gut microbiom during the trial that confirmed safe use of honey for healthy persons to consume.
- 20. Boorn KL, Khor YY, Sweetman E, Tan F, Heard TA, Hammer KA. Antimicrobial activity of honey from the stingless bee Trigona carbonaria determined by agar diffusion, agar dilution, broth microdilution and time-kill methodology. *Journal of Applied Microbiology* 108(5), 1534-1543 (2010).
- 21. Wasihun AG, Kasa BG. Evaluation of antibacterial activity of honey against multidrug resistant bacteria in Ayder Referral and Teaching Hospital, Northern Ethiopia. *SpringerPlus* 5(1), 842 (2016).
- 22. Berkhout J, Melchers M, Van MA *et al.* Pharmacodynamics of Ceftazidime and Avibactam in Neutropenic Mice with Thigh or Lung Infection. *Antimicrob Agents Chemother* 60(1), 368-375 (2015).

- 23. Toledo P, Tuon F, Arend L, Aranha JA. Efficacy of tigecycline, polymyxin, gentamicin, meropenem and associations in experimental Klebsiella pneumoniae carbapenemase-producing Klebsiella pneumoniae non-lethal sepsis. *Braz J Infect Dis* 18(5), 574-575 (2014).
- 24. Docobo-Perez F, Nordmann P, Dominguez-Herrera J *et al.* Efficacies of colistin and tigecycline in mice with experimental pneumonia due to NDM-1-producing strains of Klebsiella pneumoniae and Escherichia coli. *Int J Antimicrob Agents* 39(3), 251-254 (2012).
- 25. Lascols C, Peirano G, Hackel M, Laupland KB, Pitout JDD. Surveillance and Molecular Epidemiology of Klebsiella pneumoniae Isolates That Produce Carbapenemases: First Report of OXA-48-Like Enzymes in North America. *Antimicrobial Agents and Chemotherapy* 57(1), 130-136 (2013).
- 26. Giske C, Froding I, Hasan C *et al.* Diverse sequence types of Klebsiella pneumoniae contribute to the dissemination of blaNDM-1 in India, Sweden, and the United Kingdom. *Antimicrob Agents Chemother* 56(5), 2735-2738 (2012).
- 27. Rasheed JK, Brandon K, Wenming Z *et al.* New Delhi Metallo-β-Lactamase– producing Enterobacteriaceae, United States. *Emerging Infectious Disease journal* 19(6), 870 (2013).
- 28. Baraniak A, Izdebski R, Fiett J *et al.* NDM-producing Enterobacteriaceae in Poland, 2012-14: inter-regional outbreak of Klebsiella pneumoniae ST11 and sporadic cases. *J Antimicrob Chemother* 71(1), 85-91 (2016).
- 29. Hannan A, Qamar MU, Usman M, Ahmad K, Waheed I, Rauf K. Multidrug resistant microorganisms causing neonatal septicemia: In a tertiary care hospital Lahore, Pakistan. *African Journal of Microbiology* 7(19), 1896-1902 (2013).
- 30. Islam M, Talukdar P, Hoque A *et al.* Emergence of multidrug-resistant NDM-1producing Gram-negative bacteria in Bangladesh. *Eur J Clin Microbiol Infect Dis* 31(10), 2593-2600 (2012).
- 31. Perry J, Naqvi S, Mirza I *et al.* Prevalence of faecal carriage of Enterobacteriaceae with NDM-1 carbapenemase at military hospitals in Pakistan, and evaluation of two chromogenic media. *J Antimicrob Chemother* 66(10), 2288-2294 (2011).
- 32. Shah Pratibha J, T WM. Antibacterial activity of honey against esbl producing klebsiella pneumoniae from burn wound infections. *International Journal of Current Phamaceutical Research* 17(2), 32-36 (2015).
- 33. Henriques AF, Jenkins RE, Burton NF, Cooper RA. The effect of manuka honey on the structure of Pseudomonas aeruginosa. *Eur J Clin Microbiol Infect Dis* 30(2), 167-171 (2011).
- 34. Tan HT, Rahman RA, Gan SH, Halim AS, Hassan SA, Sulaiman SA. The antibacterial properties of Malaysian tualang honey against wound and enteric microorganisms in comparison to manuka honey. *BMC Complement Altern Med* 9 (2009).

- 35. Al-Waili N. Intravenous and intrapulmonary administration of honey solution to healthy sheep: effects on blood sugar, renal and liver function tests, bone marrow function, lipid profile, and carbon tetrachloride-induced liver injury. *J Med Food* 6(3), 231-247 (2003).
- 36. Saleem S, Naseem N, Hannan A, Nagi AH, Qamar MU, Akhtar N. Dose Related Histological Changes in Mouse Kidney After Administration of Manuka Honey. *Pakistan J. Zool.* 47(1), 235-239 (2015).
- ** The authors have described the dose related histological effects of Manuka honey on mouse kidney. They observed focal tubular epithelial degeneration, tubular epithelial coagulative necrosis, interstitial inflammation of chronic type comprising lymphocytes and plasma cells and glomerulus mesangial proliferation was observed in a dose dependent manner.