Guidelines for Pathologic Diagnosis of Mesothelioma

2023 Update of the Consensus Statement From the International Mesothelioma Interest Group

Aliya N. Husain, MD; David B. Chapel, MD; Richard Attanoos, MB, BS; Mary Beth Beasley, MD; Luka Brcic, MD, PhD; Kelly Butnor, MD; Lucian R. Chirieac, MD; Andrew Churg, MD; Sanja Dacic, MD, PhD; Francoise Galateau-Salle, MD; Kenzo Hiroshima, MD, PhD; Yin P. Hung, MD, PhD; Sonja Klebe, MD, PhD; Thomas Krausz, MD; Andras Khoor, MD, PhD; Leslie Litzky, MD; Alberto Marchevsky, MD; Kazuki Nabeshima, MD, PhD; Andrew G. Nicholson, DM; Elizabeth N. Pavlisko, MD; Anja C. Roden, MD; Victor Roggli, MD; Jennifer L. Sauter, MD; Jefree J. Schulte, MD; Michael Sheaff, MD; William D. Travis, MD; Ming-Sound Tsao, MD; Ann E. Walts, MD; Thomas V. Colby, MD

• ***Context.***—**Mesothelioma is an uncommon tumor that can be difficult to diagnose.**

Objective.—**To provide updated, practical guidelines for the pathologic diagnosis of mesothelioma.**

Data Sources.—**Pathologists involved in the International Mesothelioma Interest Group and others with expertise in mesothelioma contributed to this update. Reference material includes peer-reviewed publications and textbooks.**

Conclusions.—**There was consensus opinion regarding guidelines for (1) histomorphologic diagnosis of mesothelial tumors, including distinction of epithelioid, biphasic, and sarcomatoid mesothelioma; recognition of morphologic variants and patterns; and recognition of common morphologic pitfalls; (2) molecular pathogenesis of mesothelioma; (3) application of immunohistochemical markers to establish mesothelial lineage and distinguish mesothelioma from common morphologic differentials; (4) application of ancillary studies to distinguish benign from malignant mesothelial proliferations, including BAP1 and MTAP immunostains; novel immunomarkers such as Merlin and p53; fluorescence in situ hybridization (FISH) for homozygous deletion of *CDKN2A*; and novel molecular assays; (5) practical recommendations for routine reporting of mesothelioma, including grading epithelioid mesothelioma and other prognostic parameters; (6) diagnosis of mesothelioma in situ; (7) cytologic diagnosis of mesothelioma, including use of immunostains and molecular assays; and (8) features of nonmalignant peritoneal mesothelial lesions.**

(*Arch Pathol Lab Med.* 2024;148:1251–1271; doi: 10.5858/arpa.2023-0304-RA)

Accepted for publication January 31, 2024.

Published online April 8, 2024.

Supplemental digital content is available for this article at https://meridian.allenpress.com/aplm in the November 2024 table of contents.

From the Department of Pathology, University of Chicago, Chicago, Illinois (Husain, Krausz); the Department of Pathology, University of Michigan, Ann Arbor (Chapel); the Department of Cellular Pathology and School of Medicine, University Hospital of Wales and Cardiff University, Cardiff, United Kingdom (Attanoos); the Department of Pathology, Mount Sinai Hospital, New York, New York (Beasley); Diagnostic and Research Institute of Pathology Medical University of Graz, Graz, Austria (Brcic); the Department of Pathology & Laboratory Medicine, University of Vermont College of Medicine, Burlington (Butnor); the Department of Pathology, Brigham and Women's Hospital, Boston, Massachusetts (Chirieac); the Department of Pathology, University of British Columbia, Vancouver, British Columbia, Canada (Churg); the Department of Pathology, University of Pittsburgh Medical Center, Pittsburgh, Pennsylvania (Dacic); Laboratoire d'Anatomie Pathologique, Caen-Cedex, France (Galateau-Salle); the Department of Biochemistry and Genetics, Chiba University Graduate School of Medicine, Chiba, Japan (Hiroshima); the Department of Pathology, Massachusetts General Hospital, Boston (Hung); the Department of Anatomical Pathology, SA Pathology and Flinders University, Bedford Park SA, Australia (Klebe); the Department of Laboratory Medicine and Pathology, Mayo Clinic, Jacksonville, Florida (Khoor); the Department of Pathology and Laboratory Medicine, University of Pennsylvania Medical Center, Philadelphia (Litzky); the Department of Pathology and Laboratory Medicine, Cedars-Sinai Medical Center, Los Angeles, California (Marchevsky, Walts); the Department of Clinical Pathology, Fukuoka Tokushukai Hospital, Kasuga City, Fukuoka Prefecture, Japan (Nabeshima); the Department of Histopathology, Royal Brompton and Harefield NHS Foundation Trust, London, United Kingdom (Nicholson); the Department of Pathology, Duke University Medical Center, Durham, North Carolina (Pavlisko, Roggli); the Department of Pathology and Laboratory Medicine, Mayo Clinic, Rochester, Minnesota (Roden); the Department of Pathology and Laboratory Medicine, Memorial Sloan Kettering Cancer Center, New York, New York (Sauter, Travis); the Department of Pathology and Laboratory Medicine, University of Wisconsin, Madison (Schulte); the Department of Cellular Pathology, Barts Health NHS Trust, London, United Kingdom (Sheaff); the Department of Laboratory Medicine and Pathobiology, University of Health Network and University of Toronto, Toronto, Ontario, Canada (Tsao); and Laboratory Medicine and Pathology, Mayo Clinic Arizona, Scottsdale (Emeritus) (Colby).

The authors have no relevant financial interest in the products or companies described in this article.

This work was presented at the International Mesothelioma Interest Group meeting; June 27, 2023; Lille, France.

Attanoos provides expert testimony in asbestos litigation for claimants/plaintiffs, defendants, and on a joint basis. Roggli and Beasley consult with attorneys representing plaintiffs and defendants in asbestos litigation.

Corresponding author: Aliya N. Husain, MD, Department of Pathology, MC6101, University of Chicago Medical Center, 5841 South Maryland Ave, Room S-627, Chicago, IL 60637 (email: aliya.husain@uchospitals.edu).

Pathologic diagnosis of mesothelioma continues to evolve. These updated guidelines[1] reflect the authors' expert opinion, informed by a thorough review of relevant literature. The contents were discussed at the annual meeting of the International Mesothelioma Panel, with subsequent drafts circulated to obtain consensus among the authors. These guidelines are intended to offer a practical reference for the diagnostic pathologist, rather than a mandate.

Challenges in the morphologic classification of pleural and peritoneal mesothelioma are summarized. Morphologic hallmarks and pitfalls are reviewed, acknowledging that many pathologists lack access to some or all of the immunohistochemical and molecular assays discussed here. The role of immunostains to establish mesothelial lineage, separate benign from malignant mesothelial proliferations, and distinguish mesothelioma from other malignant mimics is presented. Given the large number of studies reported from different laboratories, sensitivity and specificity figures quoted in this article for different immunostains should be regarded as average figures obtained by literature review. The evolving role of diagnostic molecular assays is also addressed. Additional topics include recommendations regarding reporting the diagnosis of mesothelioma, the evolving concept of mesothelioma in situ, the role of cytopathology in diagnosis of mesothelioma, and features of nonmalignant peritoneal mesothelial lesions.

Approximately 85% to 90% of mesotheliomas arise in the pleura, with most of the remaining 10% to 15% affecting the peritoneum. Primary pericardial and paratesticular mesothelioma each account for roughly 1%, and considerations specific to these rare locations are not addressed. Location of the tumor (pleural versus peritoneal, or rarely pericardial, paratesticular, or at a metastatic site) and sex of the patient affect the differential diagnosis and thus the diagnostic approach. Regardless of site, a diagnosis of mesothelioma should always be based on compatible morphologic and immunohistochemical results obtained from an adequate tissue sample (typically a biopsy; less often an effusion, exfoliative, or fine-needle aspiration cytology specimen), in the context of appropriate clinical, radiographic, and (when available) surgical findings. A history of asbestos exposure should not be taken into consideration by the pathologist when confirming or excluding mesothelioma. Molecular studies might be necessary in a minority of cases.

When "mesothelioma" is diagnosed without further qualification, it is generally understood to mean diffuse mesothelioma, which represents 99% of pleural and peritoneal mesotheliomas and is characterized by disseminated involvement of the serosal-lined cavity. In contrast, localized mesothelioma (accounting for just 1% of cases) presents as a solitary, circumscribed pleural- or peritoneal-based mass, ranging from 0.5 to 20 cm, with negative effusion cytology. Localized and diffuse mesothelioma are indistinguishable under the microscope, with approximately the same distribution of epithelioid, biphasic, and sarcomatoid tumors and comparable molecular profiles.[2,3] Nonetheless, this distinction is clinically important, as localized mesothelioma has a more favorable prognosis than diffuse mesothelioma. Correlation with clinical and radiographic findings is necessary in all cases of mesothelioma to differentiate a localized from a diffuse process.

MORPHOLOGIC CLASSIFICATION OF MESOTHELIAL TUMORS

The 2021 World Health Organization (WHO) classification of mesothelioma[4] retains the 3 major histologic subtypes—epithelioid, biphasic, and sarcomatoid—but incorporates several architectural patterns and cytologic and stromal features that are prognostically significant. The diagnostic term *mesothelioma* is recommended, rather than *malignant mesothelioma*. To avoid confusion, the lesion previously termed *well-differentiated papillary mesothelioma* has been renamed *well-differentiated papillary mesothelial tumor*. As before, the term *multicystic mesothelioma* is discouraged, in favor of *(multiloculated) peritoneal inclusion cyst.*[5] In short, the term *mesothelioma* now applies only to malignant tumors.

Epithelioid Mesothelioma

Epithelioid mesothelioma accounts for 60% to 70% of pleural and 80% to 90% of peritoneal mesotheliomas.[6–9] These tumors comprise polygonal, oval, or cuboidal cells that often mimic nonneoplastic, reactive mesothelial cells. Epithelioid mesothelioma exhibits several generally familiar architectural patterns, including tubulopapillary (Figure 1), trabecular (Supplemental Figure 1, see the supplemental digital content file, containing 18 figures and 2 tables at https://meridian.allenpress.com/aplm in the November 2024 table of contents.), micropapillary (Figure 2), adenomatoid (Figure 3), and solid (Figure 4). The identified architectural patterns should be reported for each tumor in both biopsy and resection specimens, and in definitive resection specimens (ie, extended pleurectomy/decortication or extrapleural pneumonectomy); percentage representation (to the nearest 10%) of each pattern should also be reported.[10]

Tubulopapillary, trabecular, and adenomatoid patterns are associated with a more favorable prognosis. Conversely, any micropapillary component or at least 50% solid pattern is associated with worse prognosis.[11] Micropapillary pattern correlates with a higher incidence of lymphatic invasion. Necrosis is seen in 30% of epithelioid mesotheliomas and is associated with a worse prognosis.[12]

Variant cytologic and stromal features are recognized for epithelioid mesothelioma, and familiarity facilitates proper diagnosis. Those features of known prognostic significance should be reported when present.

Myxoid Stromal Features.—Rare epithelioid mesotheliomas comprise clusters of mildly atypical tumor cells in a matrix of loose myxoid stroma (Supplemental Figure 2). Epithelioid mesotheliomas with at least 50% myxoid morphology and less than 50% solid growth pattern have a favorable prognosis.[13,14]

Rhabdoid Cytologic Features.—Rhabdoid cytologic features are prognostically unfavorable, defined by a variable proportion (15%–75%) of tumor cells morphologically similar to those of rhabdomyoblastic tumors, containing cytoplasmic globules that express cytokeratins but are negative for myogenin (Supplemental Figure 3).[15]

Pleomorphic Cytologic Features.—Epithelioid mesotheliomas with pleomorphic cytomorphology—defined by nuclear enlargement, hyperchromasia, prominent nucleoli, and (often) multinucleation, forming at least 10% of the tumor—behave like sarcomatoid and biphasic mesotheliomas.[16,17] The 2021 WHO classification recommends that tumors with pleomorphic cytomorphology (Supplemental Figure 4) be classified as epithelioid, biphasic, or sarcomatoid,

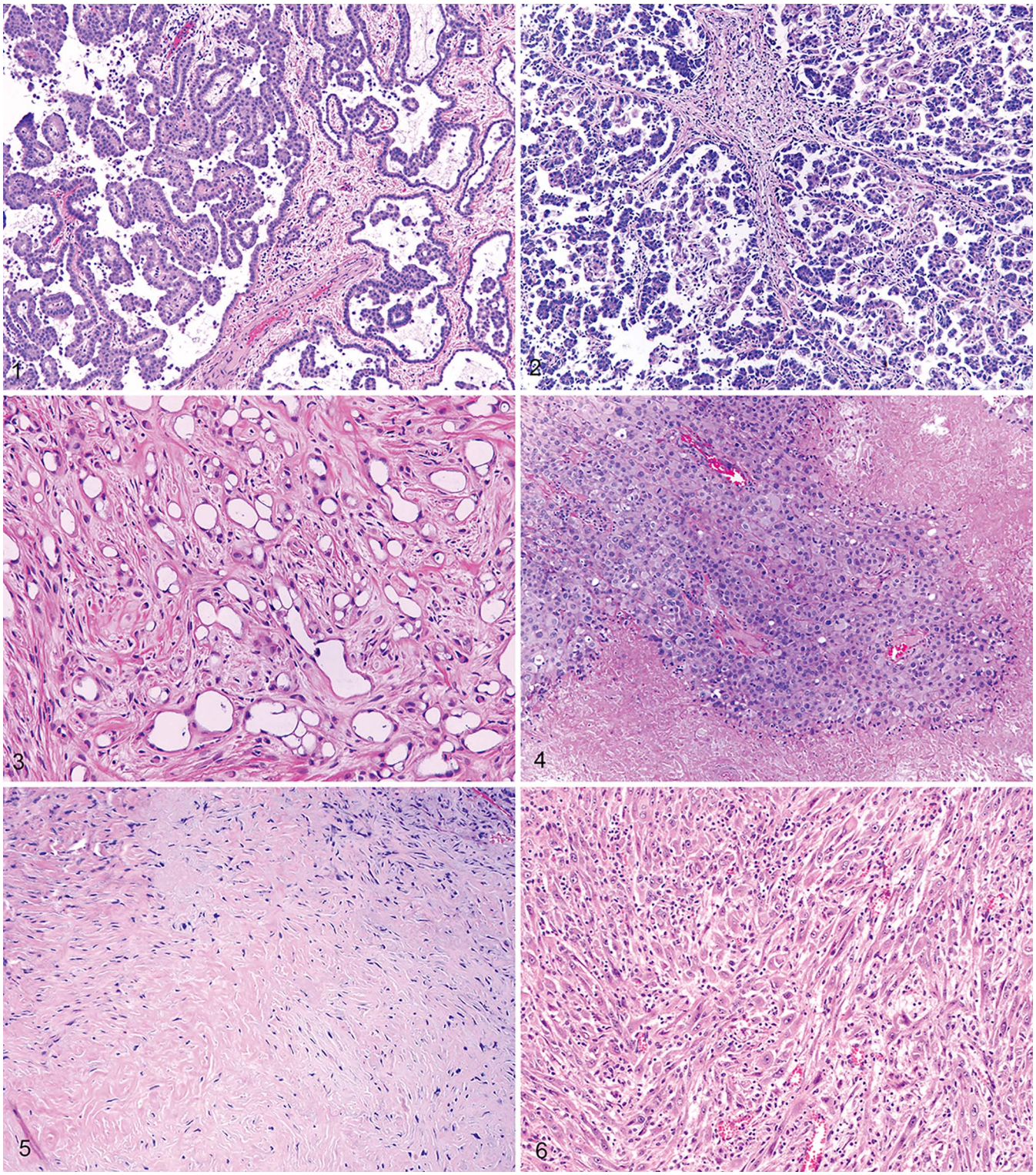

Figure 1. *Epithelioid mesothelioma, tubulopapillary architecture (hematoxylin-eosin, original magnification ×100).*

Figure 2. *Epithelioid mesothelioma, micropapillary architecture (hematoxylin-eosin, original magnification ×100).*

Figure 3. *Epithelioid mesothelioma, adenomatoid architecture (hematoxylin-eosin, original magnification ×200).*

Figure 4. *Epithelioid mesothelioma, solid architecture, with necrosis (hematoxylin-eosin, original magnification ×100).*

Figure 5. *Desmoplastic mesothelioma (hematoxylin-eosin, original magnification ×100).*

Figure 6. *Transitional mesothelioma (hematoxylin-eosin, original magnification ×100).*

based on the remaining tumor cell morphology, although the presence of a pleomorphic component should be documented and its poor prognostic significance noted.[4,18]

Lymphohistiocytoid Cytologic Features.—Mesothelioma with lymphohistiocytoid features is defined by polygonal tumor cells morphologically similar to histiocytes, admixed with a marked lymphoid infiltrate (Supplemental Figure 5, A). Immunostains might be necessary to distinguish this entity from a nonneoplastic inflammatory process, lymphoepithelial carcinoma, or lymphoma. "Lymphohistiocytoid features" does not simply refer to markedly inflamed mesothelioma; the tumor cells must show histiocytoid morphology. Mesothelioma with lymphohistiocytoid features can be classified as epithelioid, biphasic, or sarcomatoid from the morphology of the non-lymphohistiocytoid component. Lymphohistiocytoid features in sarcomatoid mesothelioma impart a favorable prognosis, although prognostic significance is less clear for epithelioid tumors.[19]

Clear Cell, Deciduoid, Signet Ring, Small Cell, and Adenoid Cystic Features.—These features are not prognostically significant (Supplemental Figure 5, B; Supplemental Figure 6). However, familiarity with these morphologies facilitates distinction, respectively, from clear cell carcinomas, sarcoma, and melanoma[20]; florid deciduosis or deciduoid carcinomas[21]; signet ring cell adenocarcinomas of the lung and gastrointestinal tract[22]; small cell carcinomas, sarcomas, and lymphomas[23]; and adenoid cystic carcinoma. Note that mesotheliomas with small cell–like morphology do not show true neuroendocrine differentiation, nor do they stain with neuroendocrine markers, and use of the term *small cell mesothelioma* is discouraged, to avoid confusion with small cell carcinoma.

Sarcomatoid Mesothelioma

Sarcomatoid mesotheliomas account for 5% to 15% of pleural and less than 5% of peritoneal mesotheliomas.[8,9,24] They are composed of infiltrating sheets of spindle cells with variable cytologic atypia (Supplemental Figure 7). Tumors can show necrosis, atypical mitoses, and/or heterologous (including rhabdomyosarcomatous, osteosarcomatous, and chondrosarcomatous) elements, which when extensive must be distinguished from true sarcomas.[25] Sarcomatoid mesothelioma has a significantly poorer prognosis than epithelioid mesothelioma.[12,24,26]

Desmoplastic Mesothelioma.—Desmoplastic mesothelioma is a pattern of sarcomatoid mesothelioma characterized by a hypocellular population of bland spindle cells, arranged in a haphazard (patternless) fashion between bands of dense collagenous stroma (Figure 5). While the stroma is similar to that seen in pleural plaque, the tumor cells are arranged in a haphazard fashion as opposed to a linear arrangement usually parallel to the surface in the latter.[27] Desmoplastic mesothelioma might not be suspected unless frankly sarcomatoid areas or areas of invasion into adipose tissue or lung are found. A diagnosis of "desmoplastic mesothelioma" requires desmoplastic features in at least 50% of a tumor in a definitive resection specimen. If desmoplastic morphology is seen in a smaller biopsy specimen, the diagnostic qualification "with desmoplastic features" is recommended.

Transitional Features.—Transitional features in mesothelioma are an uncommon and recently described pattern, defined by sheetlike growth and cytomorphology intermediate between sarcomatoid and epithelioid tumor cells, with elongated but plump and cohesive cells (Figure 6). These were likely variably classified historically, but they are now regarded as a pattern of sarcomatoid morphology, as their prognosis and transcriptomic profile is similar to sarcomatoid mesotheliomas.[28,29] Reticulin staining can be helpful in identifying the transitional pattern, as staining is present around individual cells as in sarcomatoid mesothelioma, in contrast to surrounding clusters of cells in the epithelioid subtype.[29]

Biphasic Mesothelioma

Biphasic mesothelioma accounts for 15% to 30% of pleural and 10% to 20% of peritoneal mesotheliomas.[6–9] These tumors contain malignant epithelioid and sarcomatoid components (Supplemental Figure 8), with transitional morphology regarded as sarcomatoid in this context (ie, if transitional features are seen in an otherwise epithelioid mesothelioma, a diagnosis of biphasic mesothelioma should be rendered). In a definitive resection specimen, at least 10% of each component must be present to render the diagnosis of biphasic mesothelioma. In biopsy specimens, biphasic mesothelioma should be diagnosed if malignant epithelioid and sarcomatoid components are present, regardless of the percentage of each component (ie, <10% epithelioid or sarcomatoid component does not preclude a diagnosis of biphasic mesothelioma in a biopsy—this change in the 2021 WHO classification[4] reflects the typically higher percentage of sarcomatoid morphology seen in resection versus biopsy specimens).[7,11,30] In peritoneal tumors, some evidence suggests that even focal (<10%) sarcomatoid morphology imparts a poorer prognosis than is typical of epithelioid peritoneal mesothelioma,[31] so it is prudent to note even focal (<10%) sarcomatoid growth in resected peritoneal mesotheliomas.

The prognosis of biphasic mesothelioma is intermediate between that of pure epithelioid and pure sarcomatoid mesothelioma.[8,32] While data are limited, there is some suggestion that biphasic mesotheliomas with predominant (>50%) sarcomatoid morphology have a poorer prognosis,[33,34] so the percentage contribution of the epithelioid component and the sarcomatoid component should be reported in biopsies and resections of biphasic mesothelioma.

Historically, expert pathologists showed moderate interobserver agreement in diagnosis of biphasic mesothelioma, though improved agreement can be attained through application of strict diagnostic criteria.[28,34,35] Epithelioid mesothelioma associated with a reactive spindled mesothelial population presents a challenging differential for biphasic mesothelioma, particularly when the spindled component lacks overtly atypical morphologic features. In this setting, immunohistochemical and molecular studies may help define the spindled mesothelial component as malignant (see Ancillary Studies in Diagnosis of Biphasic Mesothelioma below).

MOLECULAR PATHOGENESIS

Although an exhaustive review of the molecular biology of mesothelioma is beyond the scope of these guidelines, a brief overview is provided as context for subsequent discussion of diagnostic molecular assays and immunostains. The genes most commonly affected by somatic mutation and copy number alteration in mesothelioma are *BAP1*, *NF2*, *CDKN2A*, *TP53*, *LATS1/2*, and *SETD2*, with mutation rates

in particular genes varying by both tumor site and histotype.[36,37] Gene fusions are rare in mesothelioma, though a subset of peritoneal mesotheliomas in young patients harbor *ALK* rearrangements or *EWSR1*::*ATF1* or *EWSR1/FUS*::*CREB* fusions, while rare cases of *EWSR1*::*YY1* fusion are reported in peritoneal mesothelioma in middle-aged patients.[38–42] *ALK* rearrangements are very rarely detected in pleural mesothelioma.[43,44]

BAP1

BRCA1-associated protein-1 (BAP1) is a tumor suppressor gene encoding a deubiquitylase with roles in cell cycle regulation, cellular differentiation, cell death, and DNA damage response.[45] *BAP1* is inactivated in approximately 60% of pleural and 70% of peritoneal mesotheliomas by missense, truncating, and splice site mutations; truncating fusion events; and copy number loss via chr 3p21.1 deletion. *BAP1* mutations appear to be an early event in mesothelioma pathogenesis, representing the most common molecular alteration in reported cases of mesothelioma in situ (see Mesothelioma In Situ below). *BAP1* alterations are found more often in epithelioid than in sarcomatoid tumors.[46] Germline *BAP1* mutations produce the *BAP1* tumor predisposition syndrome (see Germline Predisposition to Mesothelioma below).

CDKN2A

CDKN2A (*p16*) resides on the chr 9p21 locus alongside *CDKN2B* (*p15INK5*), *p14RF*, and *MTAP*. Homozygous deletion of *CDKN2A* is found in approximately 70% of pleural mesotheliomas (including 90%–100% of sarcomatoid mesotheliomas and 40%–70% of epithelioid and biphasic types) but just 10% to 15% of peritoneal mesotheliomas.[47–49] *CDKN2A* point mutations are exceptionally rare in mesothelioma.[48] Like *BAP1* alterations, *CDKN2A* deletions are an early event in mesothelioma pathogenesis and are occasionally detected in mesothelioma in situ (see Mesothelioma In Situ below). Some evidence suggests that *CDKN2A* deletion plays a role in evolution from epithelioid to biphasic mesothelioma in some cases.[48] Approximately 75% to 90% of mesotheliomas with *CDKN2A* deletion show codeletion of the neighboring *MTAP* gene,[47,49] which can therefore be used as an immunohistochemical surrogate for *CDKN2A* deletion.

NF2

NF2, located in the chromosomal region 22q12, encodes Merlin, a tumor suppressor protein in the Hippo signaling pathway.[50] *NF2* inactivation in mesothelioma is predominantly via truncating mutations or gene deletion, and is somewhat more common in biphasic and sarcomatoid (~70%) than in epithelioid (~40%) tumors.[48] *NF2* inactivation appears to be a fairly late event in mesothelioma pathogenesis, and intratumoral heterogeneity for *NF2* alterations is common.[51]

ESTABLISHING MESOTHELIAL LINEAGE

Reactive and malignant mesothelial proliferations can overlap morphologically with nonmesothelial lesions and malignancies. Establishing mesothelial lineage is a crucial early step in proper diagnosis of a serosal lesion. Although mesothelial cells show certain characteristic morphologic features, panels of "mesothelial" and "epithelial" immunostains are now almost universally applied in routine diagnosis to confirm the morphologic impression of mesothelial differentiation. Markers of specific epithelial lineages also play a role, depending on the clinical and morphologic differential diagnosis. Rarely, the differential for mesothelioma includes nonepithelial (eg, mesenchymal, hematolymphoid) tumors, to which the immunopanel must be tailored.

Before undertaking immunostains for evaluation of mesothelioma, the responsible laboratory should have performed a rigorous validation to determine ideal conditions for routine use in their hands. Immunostains should be interpreted with caution in minute biopsies, in those with crush artifact (which may induce false-positive or false-negative staining), and around the edges of biopsy specimens (which may show artifactual positive immunostaining). Careful attention should be paid to avoid misinterpretation of immunostaining in entrapped benign mesothelial or epithelial structures.

Broad-Spectrum Cytokeratin

Immunohistochemical stains for broad-spectrum cytokeratin (eg, pancytokeratin, AE1/AE3, CAM 5.2, CK OSCAR) are highly sensitive for mesothelioma, including sarcomatoid mesothelioma. In one large study, 93% of sarcomatoid mesotheliomas exhibited immunoreactivity for at least 1 cytokeratin; that percentage may be even higher if a cytokeratin cocktail is used, there is adequate sampling of the tumor, and the tissue is well fixed.[24] For sarcomatoid neoplasms, cytokeratin positivity is additionally useful in excluding spindle cell sarcoma or melanoma,[52] although rare sarcomas and melanomas can be positive for cytokeratins, and areas of heterologous differentiation in mesothelioma are often cytokeratin negative. Note that reactive mesothelial stroma is also keratin positive; keratin stain does not differentiate benign from malignant mesothelial proliferations.

Broad-spectrum cytokeratins are virtually 100% sensitive for epithelioid mesothelioma. If an epithelioid malignant neoplasm causing diffuse serosal thickening is negative for multiple broad-spectrum cytokeratins, other diagnoses should be considered, such as melanoma, epithelioid hemangioendothelioma or angiosarcoma, and lymphoma.

Occasional tumors do not stain with any marker. This often reflects artifact, such as overfixation in formalin, or alcohol fixation followed by antigen retrieval (commonly used for cytology specimens), so some knowledge about the fixative is important, as is proper laboratory validation for alcohol-fixed tissue.[53–55] Assessment of internal controls is helpful. If needed, vimentin can be used to assess baseline immunoreactivity of the tissue.

Mesothelial and Epithelial Immunomarkers

The most common morphologic differential diagnosis for mesothelioma is carcinoma, and panels of mesothelial and epithelial immunomarkers are routinely used to establish mesothelial lineage and distinguish benign or malignant mesothelial proliferations from epithelial mimics. The specific markers used will depend on the differential diagnosis, and as noted above, nonepithelial (eg, mesenchymal, melanocytic, or hematolymphoid) tumors may occasionally enter the differential, requiring appropriate immunopanel modifications.

The best-characterized and most common mesothelial markers include calretinin (Supplemental Figure 9), CK5 or CK5/6 (Supplemental Figure 10), WT1 (Wilms tumor-1; Supplemental Figure 11), and podoplanin (D2-40) (Supplemental Figure 12). Each of these markers shows greater than 80% sensitivity for epithelioid mesothelial proliferations, with lower sensitivity for sarcomatoid proliferations.[56,57] HEG1 is a promising mesothelial marker for epithelioid tumors, with similar sensitivity to other mesothelial markers, and possibly greater specificity in the differential with carcinoma of the lung.[58] Importantly, none of these markers is entirely specific for mesothelial origin, and all can be positive (usually focal, though sometimes diffuse) in a subset of carcinomas.[56] Further, different mesothelial immunostains show different patterns of positive staining. For calretinin, combined cytoplasmic and nuclear staining is typically present in mesothelial cells. For WT1, only nuclear staining is considered positive, and cytoplasmic-only staining should be disregarded. CK5/6 is cytoplasmic, and D2-40 and HEG1 show membranous staining. While there is no validated standard for the percentage tumor cell staining required to be called "positive," using 10% seems like a reasonable minimum.

The most common and generally most reliable epithelial markers are claudin-4 (Supplemental Figure 13), MOC-31 (Supplemental Figure 14), and Ber-EP4, all of which show membranous staining. Of note, claudin-4 may occasionally show dotlike cytoplasmic reactivity, which should be interpreted as negative. A variety of older markers (including CEA [carcinoembryonic antigen], CD15 [LeuM1], BG-8, and B72.3) also remain reliable options. When properly validated, each of these markers is greater than 80% sensitive for epithelial lineage (albeit less sensitive for sarcomatoid carcinoma) and greater than 80% specific in distinction from mesothelial tissues.[56,57] Note that diffuse MOC-31 and Ber-EP4 expression are more specific for epithelial lineage than patchy staining, as ~10% to 15% of mesotheliomas show patchy MOC-31 or Ber-EP4 staining.[56,59]

Since none of these markers are perfectly sensitive or specific, it is recommended that, in addition to broad-spectrum cytokeratin, 2 mesothelial and 2 epithelial markers be included in a first-line immunopanel to establish mesothelial lineage. If results are concordant, the diagnosis can be considered established. If discordant, the immunopanel can be expanded for a second round of staining, with additional antibodies selected according to the differential diagnosis. A different tissue block can also be stained, if available. Given the range of reliable options and the likelihood of interlaboratory variation, no specific first-line antibody panel is recommended. Instead, each laboratory should test staining conditions for the antibodies of choice, ideally verifying sensitivity and specificity of at least 80% with appropriate controls.

Emerging evidence suggests that the novel mesothelial marker HEG1 and the epithelial marker claudin-4 may be sufficiently sensitive and specific to be used as a 2-marker panel to distinguish epithelioid mesothelioma from non–small cell lung carcinoma.[58] In the authors' experience, claudin-4 is sufficiently reliable to serve as the sole epithelial marker in most differentials[59] (though claudin-4 is not expressed in proximal renal tubules or hepatocytes and is therefore not highly sensitive for renal cell or hepatocellular carcinoma). Despite its high sensitivity, HEG1 is not yet in widespread clinical use, and its expression in 50% of serous ovarian cancers and 100% of thyroid cancers limits its application. At present, it seems prudent to continue using immunopanels to establish mesothelial lineage.[59–62]

Markers Useful in Specific Differentials

In addition to the broad-spectrum epithelial markers discussed above, immunomarkers specific to particular types of carcinoma are useful in certain differential diagnoses.

Immunohistochemistry in Diagnosis of Epithelioid Mesothelioma.—Tables 1 and 2 list markers that are useful in distinguishing epithelioid pleural mesothelioma from adenocarcinoma and squamous cell carcinoma of the lung, respectively. TTF-1 (thyroid transcription factor-1; 8G73/1 DAKO clone) and Napsin A are highly specific for lung adenocarcinoma in the differential with epithelioid mesothelioma.[63,64] WT1 is expressed in just 2% of squamous cell carcinomas and is therefore highly specific for epithelioid mesothelioma in this differential,[65] while claudin-4 and p40 (and, to a lesser degree, p63) are specific for squamous cell carcinoma in this setting.[65–69] p40 also assists in distinguishing squamous cell carcinoma from adenocarcinoma.[70]

Because most breast carcinomas express estrogen receptor, gross cystic disease fluid protein-15, and/or mammaglobin, these markers are often useful in distinguishing metastatic breast carcinoma and mesothelioma.[71] Calretinin and CK5/6 can be positive in high-grade basal-type breast carcinomas, which may also be negative for estrogen and progesterone receptor.[72,73] SOX10 expression favors breast cancer in this scenario. One-third to one-half of epithelioid mesotheliomas are positive for GATA3, limiting its usefulness in this scenario.[71,74]

Supplemental Table 1 lists markers that are considered useful in distinguishing mesothelioma and metastatic renal cell carcinoma. Because of their sensitivity and specificity, calretinin, D2-40, and CK5/6 are the best mesothelial markers in this context.[75] A panel of epithelial markers may be necessary, as claudin-4, MOC-31, and Ber-EP4 are expressed in 90%, 40%, and 40% of renal cell carcinomas, respectively. Carbonic anhydrase IX is expressed in virtually all epithelioid pleural mesotheliomas and therefore not useful to distinguish it from renal cell carcinomas.[76] PAX8 or PAX2 can be very useful, as these are expressed in most renal cell carcinomas but not in pleural mesotheliomas,[76–78] though PAX8 (using both polyclonal and monoclonal antibodies) is positive in ~15% of peritoneal mesotheliomas.[79] The sensitivity and specificity of renal cell carcinoma (RCC) marker and CD15 for renal cell carcinoma are not high.[76] Most renal cell carcinomas express CD10, but half of epithelioid mesotheliomas are also positive.[80]

Serous ovarian carcinomas are virtually always positive for WT1 and may be positive for HEG1 (50%), CK5/6 (~30%), and D2-40 (~20%).[56,81] Conversely, as noted above, ~15% of peritoneal mesothelioma are PAX8 positive, more often in women (25%) than men (5%).[79,82] Estrogen and progesterone receptor expression is rare in peritoneal mesothelioma (7% and 2%, respectively) (Table 3).[82] Strong diffuse p53 (ie, >80% staining throughout tumor) does not exclude peritoneal mesothelioma, as 15% harbor *TP53* mutation.[83]

Adenocarcinomas of the gastrointestinal tract (Supplemental Table 2) and prostate can be distinguished from

Table 1. Immunohistochemical Markers Used in the Differential Diagnosis of Pleural Epithelioid Mesothelioma Versus Lung Adenocarcinoma[a]

Marker	Current Value/Comments
Epithelioid mesothelioma (Positive mesothelioma markers)	
Calretinin	Positive in 95% of epithelioid mesotheliomas; staining is often strong and diffuse and must be both nuclear and cytoplasmic; 5%–10% of lung adenocarcinomas are positive, usually focal
Cytokeratin 5 or 5/6	Positive in 91% of epithelioid mesotheliomas; 5%–20% of lung adenocarcinomas are positive, usually focal
WT1	Positive (nuclear) in 88% of epithelioid mesotheliomas; lung adenocarcinomas virtually always negative
D2-40 (podoplanin)	Positive (membranous) in 93% of epithelioid mesotheliomas; ~3% of lung adenocarcinomas focally positive
HEG1	Positive (membranous) in 94% of epithelioid mesotheliomas; lung adenocarcinomas virtually always negative
Lung adenocarcinoma (Positive carcinoma markers)	
Claudin-4	Positive (punctate or continuous membranous staining) in 99% of lung adenocarcinomas, usually strong and diffuse; mesotheliomas virtually always negative
CEA	Positive in 84% of lung adenocarcinomas; <5% of epithelioid mesotheliomas positive, typically focal
TTF-1	Positive (nuclear) in 82% of lung adenocarcinomas, with virtually all nonmucinous lung adenocarcinomas positive; mesotheliomas are negative (8G7G3/1 DAKO clone most specific)
Napsin A	Positive (granular cytoplasmic staining) in 83% of lung adenocarcinomas; mesotheliomas virtually always negative
B72.3	Positive in 85% of lung adenocarcinomas; 2% of epithelioid mesotheliomas positive
BG8	Positive in 96% of lung adenocarcinomas; 7% of epithelioid mesotheliomas positive, typically focal
MOC-31	Positive in 92% of lung adenocarcinomas; 8% of epithelioid mesotheliomas (or, in one recent study,[59] up to 35%) are positive, usually focal
Ber-EP4	Positive in 96% of lung adenocarcinomas; 15% of epithelioid mesotheliomas (or, in one recent study,[59] up to 35%) are positive, usually focal

Abbreviations: BG8, blood group 8; CEA, carcinoembryonic antigen; TTF-1, thyroid transcription factor-1; WT1, Wilms tumor-1.

[a] Data derived from Chapel et al.[56,57]

epithelioid mesotheliomas by the demonstration of CDX2[84] and prostate-specific antigen (and more recently NKX3.1),[85] respectively. SATB2 (a marker of colorectal adenocarcinoma and osteosarcoma) is typically negative in mesothelioma.[86]

Immunohistochemistry in Diagnosis of Sarcomatoid Mesothelioma.—The role of broad-spectrum cytokeratin immunostains in the diagnosis of sarcomatoid mesothelioma is discussed above. In a cytokeratin-positive sarcomatoid malignancy, distinguishing sarcomatoid mesothelioma from sarcomatoid carcinoma requires a panel of immunomarkers, as sarcomatoid mesotheliomas are often negative for 1 or more mesothelial markers, and none of these markers is entirely specific. D2-40 and calretinin are each expressed in 50% to 60% of sarcomatoid mesotheliomas,[24,87–89] though staining may be focal, and specificity is limited, as D2-40 and calretinin each stain ~20% to 25% of sarcomatoid lung carcinomas. D2-40 reactivity in entrapped lymphatics or reactive mesothelial elements is a potential pitfall. Claudin-4, MOC31, and BerEP4 also show low sensitivity for sarcomatoid areas of carcinomas—approximately 33%, 38%, and 23%, respectively, across studies.[59] Positive staining for TTF-1, Napsin A, or p40/p63 supports a diagnosis of sarcomatoid lung carcinoma. Diffuse GATA3 expression is seen in 70% of sarcomatoid mesotheliomas, but focal GATA3 expression can also be seen in sarcomatoid lung carcinoma,[90–92] while 29% of sarcomatoid urothelial carcinomas and 50% of sarcomatoid (metaplastic) breast carcinomas express GATA3. PAX8 is positive in 44% to 69% of sarcomatoid renal cell carcinomas but generally negative in sarcomatoid mesothelioma.[93] Conversely, sarcomatoid renal cell carcinoma is reportedly negative for CK5/6 and calretinin, though CK5/6 is particularly limited by its low sensitivity for sarcomatoid mesothelioma.[75]

Synovial sarcoma is characteristically cytokeratin positive, and angiosarcoma and melanoma may also express cytokeratins. The diagnosis of synovial sarcoma can be confirmed with mutation-specific SS18-SSX and SSX-C-terminus immunostains, or with molecular confirmation of the distinctive X;18 translocation. Immunohistochemistry for TLE-1 can be used but is less specific.[94]

After extensive workup and with appropriate clinical and radiologic features, 5% to 10% of sarcomatoid mesotheliomas are cytokeratin negative.[25,89,95,96] In the absence of convincing cytokeratin positivity, positive calretinin and/or D2-40 staining should not be interpreted as evidence of mesothelial differentiation, as these markers are variably positive in some sarcomas (including synovial sarcoma, malignant peripheral nerve sheath tumor, and angiosarcoma),[87,97] for which additional immunohistochemical markers would be warranted. The expanded differential might include epithelioid hemangioendothelioma, angiosarcoma, liposarcoma, myogenic or neurogenic sarcoma, undifferentiated pleomorphic sarcoma,

Table 2. Immunohistochemical Markers Used in the Differential Diagnosis of Pleural Epithelioid Mesothelioma Versus Squamous Cell Carcinoma of the Lung[a]

Marker	Current Value/Comments
Epithelioid mesothelioma (Positive mesothelioma markers)	
Calretinin	Positive in 95% of epithelioid mesotheliomas; staining is often strong and diffuse and must be both nuclear and cytoplasmic; 40% of lung squamous cell carcinomas positive, usually focal
CK5/6	Positive in 91% of epithelioid mesotheliomas; 98% of lung squamous cell carcinomas positive
WT1	Positive (nuclear) in 88% of epithelioid mesotheliomas; 2% of lung squamous cell carcinomas are positive
D2-40 (podoplanin)	Positive (membranous) in 93% of epithelioid mesotheliomas; 60% of lung squamous cell carcinomas positive
HEG1	Positive (membranous) in 94% of epithelioid mesotheliomas; negative in lung squamous cell carcinomas
Lung squamous cell carcinoma (Positive carcinoma markers)	
Claudin-4	Positive (punctate or continuous membranous staining) in 95% of lung squamous cell carcinomas; mesotheliomas virtually always negative
CEA	Positive in 92% of lung squamous cell carcinomas; <5% of epithelioid mesotheliomas positive, typically focal
p40 or p63	Positive (nuclear) in >95% of lung squamous carcinomas, typically strong and diffuse; 5% and 15% of epithelioid mesotheliomas are positive for p40 and p63, respectively
BG8	Positive in 80% of lung squamous cell carcinomas; 7% of epithelioid mesotheliomas positive, typically focal
MOC-31	Positive in 91% of lung squamous carcinomas; 8% of epithelioid mesotheliomas (or, in one recent study,[59] up to 35%) are positive, usually focal
Ber-EP4	Positive in 87% of lung squamous carcinomas; 8% of epithelioid mesotheliomas (or, in one recent study,[59] up to 35%) are positive, usually focal

Abbreviations: BG8, blood group 8; CEA, carcinoembryonic antigen; CK, cytokeratin; WT1, Wilms tumor-1.

[a] Data derived from Chapel et al.[56,57]

malignant solitary fibrous tumor, melanoma, and histiocytic sarcomas. Morphology and clinical context should guide the differential and selection of appropriate immunohistochemical stains. Note that muscle-specific actin (HHF-35) and α-smooth muscle actin are often positive (occasionally diffusely) in sarcomatoid mesothelioma,[98] though desmin expression is quite rare in sarcomatoid mesothelioma.[98,99] Rare tumors cause diffuse pleural thickening, show extensive heterologous differentiation (eg, osteosarcomatous), and are negative for cytokeratin and mesothelial

Table 3. Peritoneal Mesothelioma Versus Serous Ovarian Carcinoma[a]

	Mesothelioma Markers
Calretinin	Positive in 85%–100% of peritoneal mesotheliomas; 5% of SOCs positive
Podoplanin (D2-40)	Positive in 93%–96% of peritoneal mesotheliomas but also 20% of SOCs
CK5/6	Positive in 53%–100% of peritoneal mesotheliomas but also 30% of SOCs
WT1	Positive in 95% of peritoneal mesotheliomas and virtually 100% of SOCs
HEG1	Positive in 50% of SOCs
	Epithelial Markers in Serous Ovarian Carcinoma
Claudin-4	Positive in 98% of SOCs. Negative in peritoneal mesotheliomas
MOC-31	Positive in 98% of SOCs and just 5% of peritoneal mesotheliomas
BG8	Positive in 73% of SOCs and 3%–9% of peritoneal mesotheliomas
Estrogen receptor	Positive in 60%–93% of SOCs; positive in 7% of peritoneal mesotheliomas
Progesterone receptor	Positive in most SOCs but only 2% of peritoneal mesotheliomas
PAX8	Positive in virtually all SOCs; 15% of peritoneal mesotheliomas positive (including 25% of peritoneal mesotheliomas in women)
Ber-EP4	Positive in 98% of SOCs and 9%–13% of peritoneal mesotheliomas
B72.3	Positive in 80% of SOCs, though often only focal; 0%–3% of peritoneal mesotheliomas positive
CEA	Positive in 10% of SOCs and 0% of peritoneal mesothelioma, but sensitivity in SOCs is too low compared with other choices

Abbreviations: BG8, blood group 8; CEA, carcinoembryonic antigen; CK, cytokeratin; SOC, serous ovarian carcinoma; WT1, Wilms tumor-1.

[a] Data derived from Chapel et al.[56,57]

markers. After exclusion of a separate primary, these can be regarded as consistent with mesothelioma.

Histochemical Stains for Cytoplasmic Mucin

In current practice, histochemical staining is rarely used by experienced practitioners to distinguish mesothelioma from carcinoma (eg, in tumors expressing contradictory immunohistochemical markers). The cytoplasmic epithelial mucin in adenocarcinomas is positive by periodic acid–Schiff after diastase digestion (PAS-D) or by Alcian blue after hyaluronidase treatment. In contrast, cytoplasmic vacuoles in mesothelioma are generally negative by PAS-D, and the cytoplasmic hyaluronic acid in mesotheliomas stains positively with Alcian blue but is digestible by hyaluronidase.[100] PAS-D can be positive in hyaluronidase crystals. Mucicarmine can be positive in mesothelioma or adenocarcinoma and is not recommended for this distinction.

Electron Microscopy

The ultrastructural features of mesothelioma are well described.[101] However, the advent of novel immunomarkers has reduced the role of electron microscopy in routine diagnosis. Electron microscopy occasionally helps establish a diagnosis of mesothelioma when immunohistochemistry is equivocal, though tumors without diagnostic morphologic and immunophenotypic features of mesothelioma frequently lack specific ultrastructural findings, as well.[102,103] Formalin-fixed material retrieved from a paraffin block may be satisfactory, as microvilli and tonofilament bundles tend to be preserved. As routine diagnostic experience with electron microscopy wanes, such cases are likely best referred to subspecialists with expertise in this domain.

DISTINGUISHING BENIGN VERSUS MALIGNANT MESOTHELIAL PROLIFERATIONS

Separating benign from malignant mesothelial proliferations requires certainty that the process is mesothelial (see Establishing Mesothelial Lineage above). The diagnostic approach used when distinguishing reactive mesothelial hyperplasia from epithelioid mesothelioma differs from that used when distinguishing fibrous pleuritis from desmoplastic mesothelioma.[104] While morphology is paramount, a supportive immunophenotype is necessary for a definitive diagnosis of mesothelioma. The role of molecular studies in routine diagnosis is also evolving.

Reactive Mesothelial Hyperplasia Versus Epithelioid Mesothelioma

Reactive mesothelial proliferations may mimic mesothelioma, as they can show high cellularity, numerous mitoses, cytologic atypia, necrosis, papillary formations, and mesothelial entrapment within fibrosis, mimicking invasion (Figure 7).[104] Morphologic features that help distinguish reactive mesothelial hyperplasia from mesothelioma are summarized in Table 4.

Demonstration of tissue invasion is a key feature in diagnosis of mesothelioma (Supplemental Figure 15). Invasion by mesothelioma is often subtle, involving only a few layers of collagenous tissue subjacent to the mesothelial space and eliciting no obvious desmoplastic reaction. Invasion may be highlighted with immunostains, such as pancytokeratin or calretinin. However, inflammatory pleural processes can entrap mesothelial cells in granulation tissue deep to the pleura, typically arranged parallel to the pleural surface. Tubular collections of reactive mesothelial cells may also be seen, again parallel to the pleural surface. These patterns do not connote malignancy. Diagnosis is best performed in a well-oriented specimen (ie, cut perpendicularly to the pleural surface, including the full thickness of the pleura with adjacent adipose tissue, skeletal muscle, and/or lung parenchyma), as a tangential section (ie, taken parallel to the pleural surface) can give a false impression of a full-thickness mesothelial proliferation.

When a substantial amount of solid, malignant tumor (ie, tumor nodule[s]) with histologic features of mesothelioma is identified, the presence of invasion is not required for diagnosis. Tumor necrosis is also a feature of malignancy.

Fibrous Pleuritis Versus Sarcomatoid or Desmoplastic Mesothelioma

Identification of malignant features in desmoplastic mesothelioma requires adequate tissue, and large surgical biopsy samples are generally (but not always) needed. Features separating fibrous pleuritis from desmoplastic mesothelioma are shown in Table 5.

Fibrous pleuritis tends to show a uniformity of growth, with regular sheets and sweeping parallel fascicles of bland spindle cells that respect mesothelial boundaries. In contrast, sarcomatoid or desmoplastic mesothelioma shows disorganized growth, haphazardly intersecting fascicles, and expansile nodules of varying sizes with abrupt demarcation and changes in cellularity between nodules and their surrounding tissue (Figure 8, A). These different patterns can be highlighted by a broad-spectrum cytokeratin immunostain. Note that reactive mesothelial stroma is also keratin positive; keratin stain does not differentiate benign from malignant mesothelial proliferations; however, it can show the pattern of growth.

Stromal invasion is often more difficult to recognize in spindle cell than in epithelioid proliferations, as the invasive malignant cells in the former are often deceptively bland, resembling fibroblasts. Broad-spectrum cytokeratin staining is invaluable in highlighting bland, cytokeratin-positive malignant cells in areas where they would not normally be present (eg, adipose tissue, skeletal muscle, or lung or other visceral tissue in the pleura or peritoneum) (Figure 8, B). Although identification of invasion is often straightforward with the aid of broad-spectrum cytokeratin staining, fatlike spaces (termed *fake fat*) can be encountered in organizing pleuritis, probably reflecting artifactual changes in dense, fibrous connective tissue (Figure 9, A).[105] In such cases, horizontally oriented, cytokeratin-positive cells may be seen around the fatlike spaces (Figure 9, B). In addition, S100 protein, laminin, and collagen IV are usually positive in true adipose tissue and can help distinguish it from "fake fat," which is negative for all 3 markers (Figure 9, C).

Immunohistochemical and Molecular Studies

In small biopsy specimens, morphology alone may be inadequate for a definitive diagnosis of malignancy. Many immunostains previously purported to distinguish benign from malignant mesothelial proliferations—including GLUT1, IMP3, desmin, and epithelial membrane antigen (EMA)—are of little diagnostic value in individual cases. However, loss of

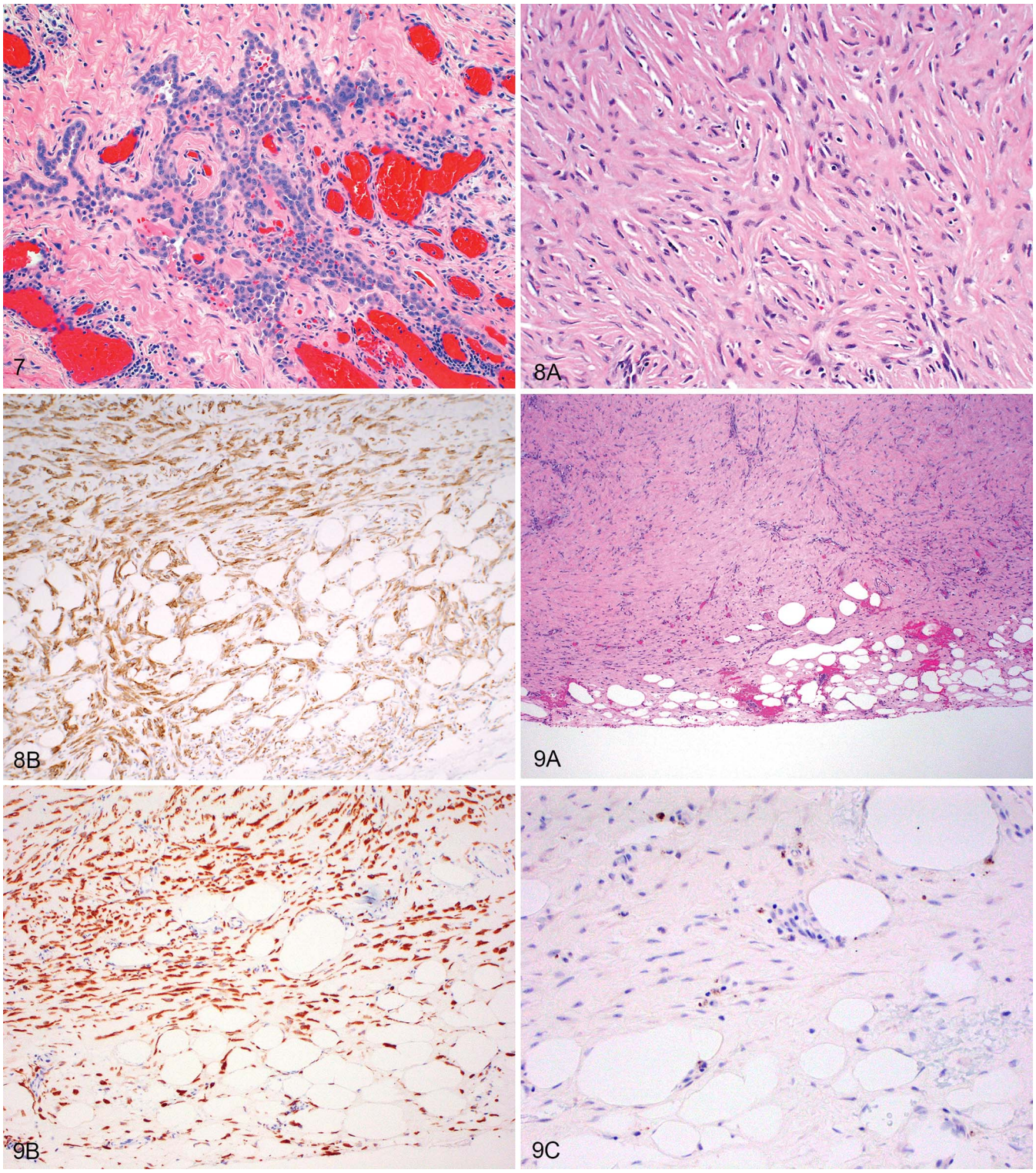

Figure 7. *Reactive mesothelial hyperplasia within fibrous tissue mimicking invasion (hematoxylin-eosin, original magnification ×100).*

Figure 8. *Desmoplastic mesothelioma. A, Bland-appearing spindle cells with haphazard growth. B, In a different focus, keratin highlights infiltration into fat (hematoxylin-eosin, original magnification ×100 [A]; original magnification ×100 [B]).*

Figure 9. *"Fake fat." A, Fake fat in a pleural biopsy specimen from a patient with effusion and fibrosis. B, Keratin AE1/AE3 highlights horizontal, keratin-positive, reactive spindle cells around fake fat. C, S100 is negative in fake fat (hematoxylin-eosin, original magnification ×40 [A]; original magnifications ×100 [B] and ×200 [C]).*

Table 4. Reactive Versus Malignant Mesothelial Proliferations	
Mesothelial Hyperplasia	**Epithelioid Mesothelioma**
Morphologic Features	
Absence of stromal invasion (beware of entrapment and en face cuts)	Stromal invasion usually apparent (highlight with pancytokeratin staining)
Cellularity may be prominent but is confined to the mesothelial surface/pleural space and is not in the stroma	Dense cellularity, including cells surrounded by stroma
Simple papillae; single cell layers	Complex papillae; tubules and cellular stratification
Loose sheets of cells without stroma	Cells surrounded by stroma ("bulky tumor" may involve the mesothelial space without obvious invasion)
Necrosis rare	Tumor necrosis present (occasionally)
Inflammation common	Inflammation usually minimal
Uniform growth (highlighted with cytokeratin staining)	Expansile nodules; disorganized growth (highlighted on cytokeratin staining)
Ancillary Studies[46,48,56,82,130]	
BAP1 loss	
100% specific for malignancy in differential with reactive mesothelium	
50%–60% sensitive for pleural mesothelioma	
60%–70% sensitive for peritoneal mesothelioma	
Sensitivity greater for epithelioid than biphasic/sarcomatoid	
MTAP loss	
100% specific for malignancy in differential with reactive mesothelium	
50% sensitive for pleural mesothelioma	
Sensitivity greater for biphasic/sarcomatoid than epithelioid	
5%–10% sensitive for peritoneal mesothelioma	
CDKN2A homozygous deletion	
100% specific for malignancy in differential with reactive mesothelium	
70% sensitive for pleural mesothelioma	
Sensitivity greater for biphasic/sarcomatoid than epithelioid	
10%–15% sensitive for peritoneal mesothelioma	

Abbreviation: MTAP, methylthioadenosine phosphorylase.

nuclear BAP1 by immunohistochemistry, loss of cytoplasmic methylthioadenosine phosphorylase (MTAP) by immunohistochemistry, and homozygous deletion of *CDKN2A* by FISH, though not present in all cases of mesothelioma, are by definition never found in benign mesothelium (Supplemental Figures 16 and 17).[48,106–113] Both BAP1 and MTAP immunostains must be interpreted in the presence of a positive internal control, typically intratumoral inflammatory or stromal cells. These 3 techniques are very useful and can be applied in an algorithmic fashion in both tissue sections and cell block preparations (Figure 10).

Sensitivities of BAP1 immunohistochemistry, MTAP immunohistochemistry, and *CDKN2A* FISH depend on both tumor histologic subtype and primary site. Loss of nuclear BAP1 staining is seen in 60% to 70% of epithelioid pleural mesotheliomas but just 20% of sarcomatoid

Table 5. Fibrous Pleuritis Versus Sarcomatoid or Desmoplastic Mesothelioma	
Fibrous Pleuritis	**Desmoplastic Mesothelioma**
Storiform pattern not prominent	Storiform/haphazard pattern often prominent
Absence of stromal invasion	Stromal invasion present (highlight with pancytokeratin staining)
Necrosis, if present, is at the surface of epithelioid mesothelial cells (where there is often associated acute inflammation)	Bland necrosis of paucicellular, collagenized tissue
Uniform thickness of the process	Disorganized growth, with uneven thickness, expansile nodules, and abrupt changes in cellularity
Hypercellularity at the surface with maturation and decreased cellularity deeper in the tissue (so-called zonation)	Lack of maturation from the surface to the depths of the process
Perpendicularly oriented vessels	Paucity of vessels, without orientation
Usually Not Useful	
Cellularity	
Atypia (unless severe)	
Mitotic activity unless numerous atypical mitotic figures	

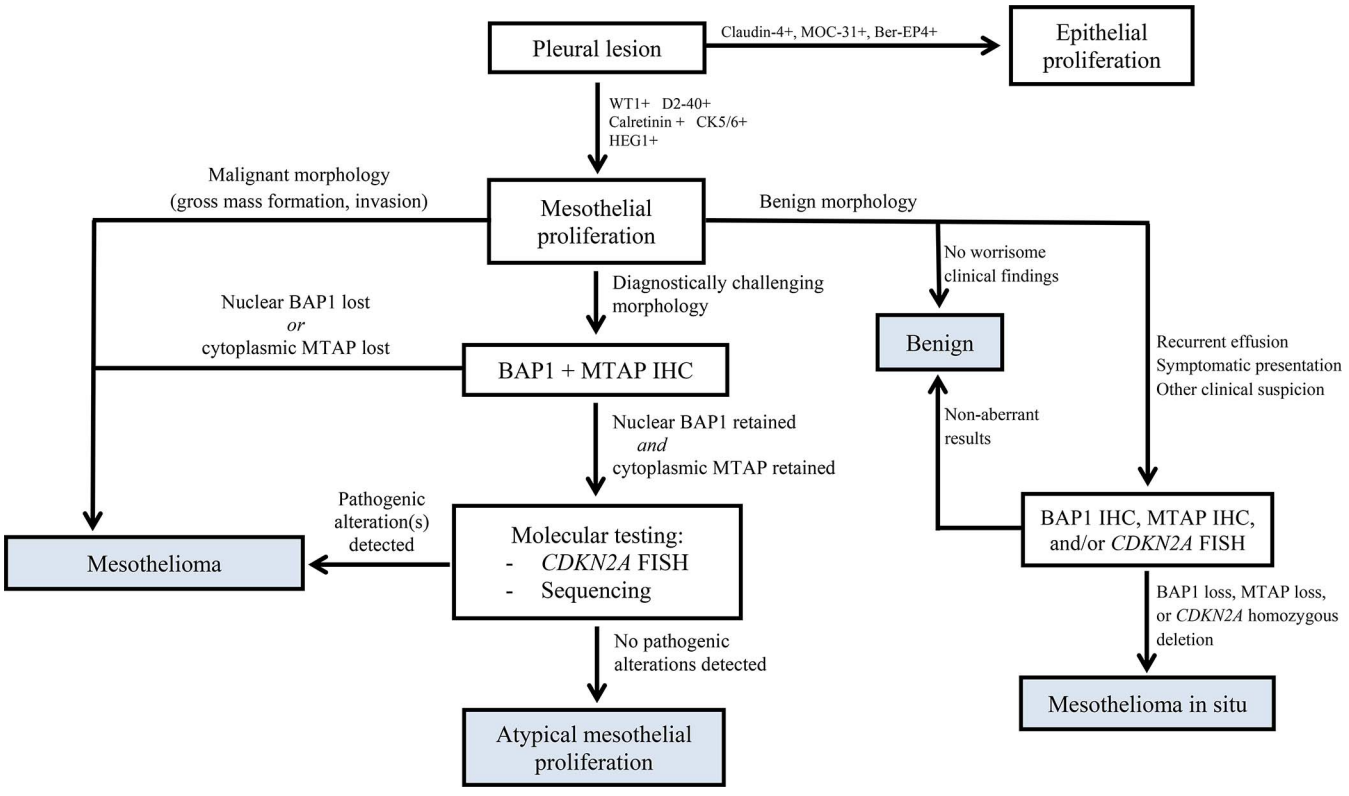

Figure 10. *Algorithm for tissue diagnosis of mesothelial proliferations. An immunopanel of 2 epithelial and 2 mesothelial markers is generally advisable for confirming mesothelial lineage. Abbreviations: CK, cytokeratin; D2-40, podoplanin; FISH, fluorescence in situ hybridization; IHC, immunohistochemistry; WT1, Wilms tumor-1.*

tumors.[48,107,112,114] Conversely, *CDKN2A* deletion and corresponding loss of cytoplasmic MTAP staining are seen in 60% and 40% of epithelioid pleural mesotheliomas, respectively, compared to 93% and 75%, respectively, of sarcomatoid pleural mesotheliomas.[107,115,116] Recent data indicate that MTAP immunohistochemistry may be significantly less sensitive than *CDKN2A* FISH in desmoplastic mesothelioma, given its scant cytoplasm, highlighting the continued role of *CDKN2A* FISH in clinical diagnosis.[116]

By primary site, BAP1 loss is seen in 50% to 60% of pleural and 60% to 70% of peritoneal mesotheliomas. Conversely, MTAP loss is seen in 50% of pleural compared to just 5% to 10% of peritoneal mesotheliomas, reflecting the different proportions of histologic subtypes and relative rates of underlying *CDKN2A* deletion at these sites.[48,83]

BAP1 loss can also support a diagnosis of mesothelioma in the differential with certain carcinomas. In particular, BAP1 loss is seen in less than 1% of lung cancers and serous ovarian carcinomas.[117,118] However, BAP1 loss is not specific for mesothelioma in isolation or in all contexts, as it may be seen in ~15% of clear cell renal cell carcinomas and in subsets of intrahepatic cholangiocarcinoma, thymic carcinoma, and melanoma. MTAP loss does not help distinguish mesothelioma from other malignancies in any reported context.

p53 immunostaining has a controversial history in diagnosis of mesothelioma, largely because of prior misunderstanding about wild-type versus aberrant staining, but recent data indicate that strong diffuse p53 immunostaining (ie, in ≥80% of tumor cells) can be seen in mesothelioma but not in reactive mesothelial proliferations. Sensitivity is limited, with strong diffuse p53 staining seen in only ~10% to 15% of pleural mesotheliomas, including rare cases in which this might be the only immunohistochemical evidence for malignancy.[48,119] There is conflicting data on the specificity of null-pattern (ie, complete absence of) p53 staining for underlying *TP53* mutation.

Homozygous or heterozygous *NF2* deletion (detected by FISH or molecular sequencing) is specific for mesothelioma in the differential with reactive mesothelial proliferation.[120] In recent reports, immunohistochemical loss of the *NF2* protein product, Merlin, correlates strongly with underlying *NF2* mutation, and Merlin loss has been detected in 40% to 50% of pleural mesotheliomas.[48,121] Preliminary results are promising, but full endorsement of Merlin immunohistochemistry for this application awaits additional data.

Ancillary Studies in Diagnosis of Biphasic Mesothelioma.—Morphology alone cannot always reliably distinguish biphasic mesothelioma from epithelioid mesothelioma associated with a reactive spindled mesothelial population. Immunohistochemical and molecular studies can attempt to establish a clonal relationship between the epithelioid and spindled populations. Although studies using this approach have shown variable results,[34,122–124] recent data show strong concordance for BAP1 staining pattern (ie, lost versus retained) in the epithelioid and sarcomatoid components of biphasic mesothelioma. In contrast, MTAP staining is more often discordant, with retained expression in the epithelioid component and loss in the sarcomatoid component.[48] At present, it is recommended that BAP1 or MTAP loss (or *CDKN2A* deletion by FISH) in the spindle cell component of a biphasic mesothelial proliferation be regarded as evidence of malignancy (ie, supporting diagnosis of biphasic mesothelioma). Conversely, if BAP1 or MTAP loss is confined to the epithelioid component (ie, retained expression in the spindled component), a diagnosis of biphasic

Table 6. Grading of Epithelioid Pleural Mesothelioma

MSKCC Grading System for Pleural Epithelioid Mesothelioma (Kadota et al,[128] 2012)

		Score	
Nuclear atypia	Mild (uniform nuclear size and shape)	1	
	Moderate (intermediate-sized nuclei with slight irregularity of shape)	2	
	Severe (bizarre, enlarged, variably sized nuclei; at least 2:1 variation in nuclear size)	3	
Mitotic index (per 10 high-power fields [×40 objective, 0.237-mm^2 field of view])	0–1	1	
	2–4	2	
	≥5	3	
			Composite Nuclear Grade
Combined atypia and mitosis scores		2–3	I
		4–5	II
		6	III

Modified Grading System for Pleural Epithelioid Mesothelioma

Consensus 2-Tier Grading System (Nicholson et al,[11] 2020)	Grade Group (Rosen et al,[12] 2018)		Median Survival, mo (Rosen et al,[12] 2018)
Low grade	1	MSKCC grade I, no tumor necrosis	29
	2	MSKCC grade I, with tumor necrosis, *OR* MSKCC grade II, no tumor necrosis	16
High grade	3	MSKCC grade II, with tumor necrosis	10
	4	MSKCC grade III	8

Abbreviation: MSKCC, Memorial Sloan Kettering Cancer Center.

mesothelioma should be made only if the spindled population shows unequivocal morphologic features of malignancy.

Molecular Sequencing in Routine Diagnosis and Management.—Tumor molecular profiling with large next-generation sequencing panels has the potential to provide diagnostic, prognostic, and therapeutic information in a single assay. In one study of resection specimens, a 447-gene next-generation sequencing panel showed 95% sensitivity for diagnosis of mesothelioma.[48] At present, routine genomic sequencing of mesotheliomas is performed only in select referral or academic centers, and it is not currently recommended for routine clinical use. Immunohistochemical studies remain the ancillary assay of choice, with targeted molecular studies (eg, *CDKN2A* FISH, *ALK* FISH, sequencing) in select cases.

RECOMMENDATIONS FOR ROUTINE REPORTING OF MESOTHELIOMA

The International Collaboration on Cancer Reporting has recently published a 3rd edition to their guidelines for reporting mesothelioma, which provide a valuable resource for routine practice.[125]

Staging Pleural Mesothelioma

The Union for International Cancer Control and American Joint Committee on Cancer (AJCC) *Cancer Staging Manual*, 8th edition,[126] represents the most widely applied TNM system and should be reported for all pleural mesotheliomas resected via extended pleurectomy/decortication or extrapleural pneumonectomy (now rarely performed). The TNM staging system for pleural mesothelioma evaluates resectability but is generally not a good predictor of prognosis. Importantly, the AJCC 8th edition does not include mesothelioma in situ. There is no consensus TNM staging for peritoneal, pericardial, or paratesticular mesothelioma.

Pathologic Predictors of Prognosis and Therapy Responsiveness

The 2021 WHO classification[4] also recognizes a variety of important pathologic factors beyond tumor histologic subtype (ie, favorable prognosis for epithelioid, intermediate prognosis for biphasic, and poor prognosis for sarcomatoid tumors).[10,127] As noted above, certain architectural, cytologic, and stromal features are linked to prognosis, and pathologists should routinely report this information.[11] In brief, prognostically favorable morphologic findings include tubulopapillary, trabecular, and adenomatoid architecture; low nuclear grade; high tumor-associated immune microenvironment (eg, lymphohistiocytoid cytologic features); and myxoid-rich stromal matrix.[12,13,128] Conversely, adverse prognosis is associated with any micropapillary or greater than 50% solid architecture; high nuclear grade; rhabdoid, pleomorphic, transitional, or desmoplastic morphology; and necrosis.[15–17,29]

Grading Epithelioid Mesothelioma.—Several studies have validated a 3-tiered grading system for epithelioid mesothelioma of the pleura and peritoneum, based on mitotic activity and nuclear atypia.[8,12,128] After clinician input at a multidisciplinary meeting of mesothelioma experts, necrosis was added to mitotic activity and nuclear atypia to create a 2-tiered grading system (ie, low versus high grade),

which better facilitates clinical decision-making (Table 6). The prognostic significance of the 2-tiered system has been validated in a large series of pleural mesothelioma,[11,26] though its applicability to peritoneal mesothelioma remains unclear.[8] When assigning nuclear grade, tumor foci with the highest-grade features should be used. The current 2021 WHO classification recommends routine reporting according to this 2-tiered grading system for biopsies and resections of epithelioid diffuse pleural mesothelioma.[4]

Molecular Prognostic Factors.—Homozygous deletion of *CDKN2A* and MTAP loss by immunohistochemistry both portend poor prognosis (shorter overall and disease-free interval) among mesothelioma cases.[36,129,130] In contrast, loss of nuclear BAP1 by immunohistochemistry is a favorable prognostic marker, at least partly reflecting the significantly improved prognosis and treatment responsiveness in patients with germline *BAP1* mutation.[131,132] Rates of *CDKN2A* deletion, MTAP loss, and BAP1 correlate with tumor histologic subtype and primary site (see Distinguishing Benign Versus Malignant Mesothelial Proliferations above).

Germline Predisposition to Mesothelioma

Germline testing should now be considered for all patients with mesothelioma, as it affords improved response to platinum-based chemotherapy and relatively favorable prognosis (despite advanced stage at presentation), potential access to novel therapies, and genetic counseling for the patient and family, which is relevant to surveillance for other tumors.[132–134]

Genomic profiling indicates that at least 12% of mesotheliomas arise in carriers of pathogenic germline mutations.[45,132,133,135] *BAP1* germline mutations (which cannot be distinguished from somatic mutations by BAP1 immunohistochemistry) account for approximately half of such cases. The prevalence of germline predisposition is higher in younger patients (ie, germline mutations identified in >50% of patients with mesothelioma and younger than 50 years[134]), in those with peritoneal disease, in tumors with low-grade epithelioid morphology and a high tumor immune response, in patients with longer overall survival (median survival >5 years[135]), and in those with a personal or family history of multiple cancers (especially melanoma, clear cell renal cell carcinoma, and breast cancer).[132]

Targeted Therapies

Pathogenic germline mutations in patients with mesothelioma most commonly affect DNA damage repair pathways, which serve as a potential therapeutic target for poly (ADP-ribose) polymerase (PARP) inhibitors.[136] Use of PARP inhibitors alone or combined with platinum-based regimens in mesotheliomas with germline homologous recombination defects is under evaluation.

US Food and Drug Administration approval for combined nivolumab and ipilimumab in untreated unresectable diffuse pleural mesothelioma followed publication of the CheckMate 743 trial.[137] The benefits are primarily observed among patients with nonepithelioid disease, which is typically most refractory to conventional chemotherapy. By immunohistochemistry, PD-L1 is positive (>1% tumor cell staining) in 10% to 49% of epithelioid, 9% to 67% of biphasic, and 22% to 100% of sarcomatoid mesotheliomas,[138–140] with some variability between PD-L1 antibody clones.[139,140] Routine PD-L1 immunostaining is not currently indicated for mesothelioma.

ALK rearrangements can be identified by immunohistochemistry or molecular testing in a small number of mesotheliomas, with a predilection for children and young adults, women, and peritoneal tumors.[40,141,142] *ALK* rearrangement appears mutually exclusive with other genetic events commonly observed in mesothelioma. *ALK*-fusion–positive peritoneal mesotheliomas afford a small group of patients access to novel targeted treatment with tyrosine kinase inhibitors, with reportedly dramatic treatment response.[143] There is no formal guideline on screening for *ALK* rearrangement in mesothelioma, but given its clinical implications, it appears reasonable to perform ALK immunohistochemistry in young patients and patients with peritoneal tumors, particularly if other molecular alterations (eg, BAP1 loss, MTAP loss, Merlin loss) are not detected.

MESOTHELIOMA IN SITU

Mesothelioma in situ (MIS) as the noninvasive precursor to diffuse mesothelioma was initially proposed in 1992.[144] The morphology of MIS is now recognized as variable and includes flat or cuboidal cells with or without cytologic atypia, small or complex papillary proliferations, or small surface nodules with moderate to severe cytologic atypia. Invasion is absent by definition, and there must be no clinically or radiographically identifiable mass lesion or diffuse process. MIS cannot be diagnosed by morphology alone, and immunohistochemical loss of nuclear BAP1 and/or demonstration of *CDKN2A* homozygous deletion (by FISH or by MTAP immunohistochemistry) must also be demonstrated on a rigorously validated assay with appropriate controls (Figure 11, A through D).[47,111,112,115,145–147]

There are no published criteria on minimum acceptable sample size, but caution is warranted when biopsy samples are very small or crushed. The WHO recommends thoracoscopic evaluation with large biopsy specimens (ideally 100–200 mm^2) from different areas of the pleura in patients with nonresolving effusions.[4] Similarly, no criteria are published for which samples should be tested for BAP1, MTAP, and *CDKN2A* alterations, but a low threshold is suggested for patients with unexplained recurrent effusions, history of occupational exposures, genetic predisposition, history of chest radiation, or atypical histologic features.

The differential diagnosis of MIS includes reactive mesothelial atypia and well-differentiated papillary mesothelial tumor (WDPMT), depending on lesional architecture.[148,149] BAP1 and MTAP immunostains should be performed in WDPMT-like lesions identified on investigation of an effusion or related symptoms, with aberrant results supporting MIS with WDPMT-like morphology, in the correct clinical context. Absence of BAP1, MTAP, and *CDKN2A* alterations does not exclude MIS, and an expert opinion is advisable in difficult cases, given the potential for malignant behavior.

The WHO classification[4] currently only describes MIS in the pleural space, but peritoneal, pericardial, and paratesticular presentations are described, and the same diagnostic criteria can be applied.[150–152] At present, MIS has only been established for epithelioid mesothelioma.

The 2021 WHO classification[4] emphasizes that MIS is a multidisciplinary diagnosis. Communication with the clinical team is especially important because time to progression may range from 1 year[146,149] to 15 years.[153] No treatment guidelines exist currently.

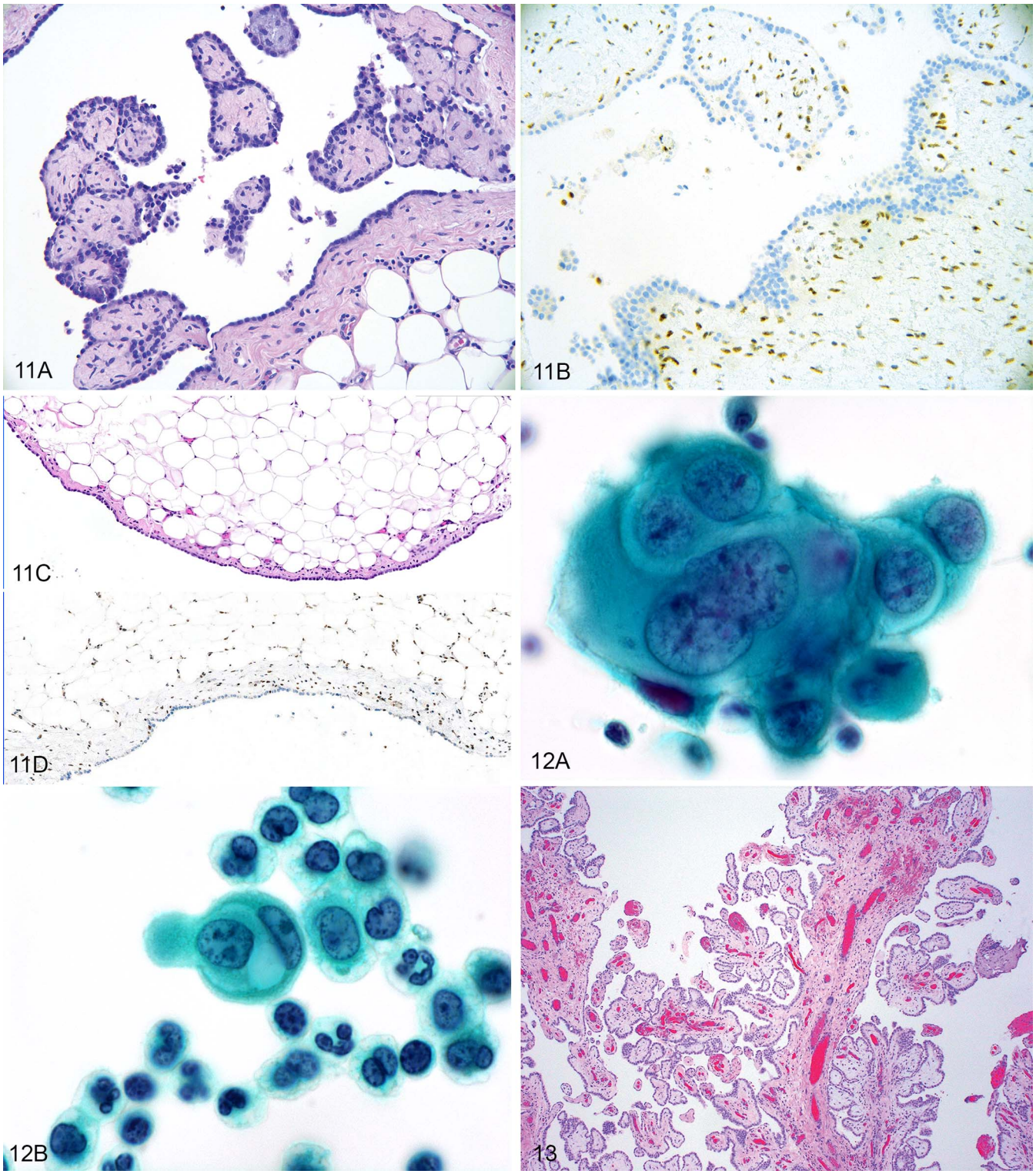

Figure 11. *Mesothelioma in situ. A, Papillary proliferation lined by a flat, cytomorphologically banal mesothelium, with (B) BAP1 loss. C, A separate case shows flat mesothelial lining with (D) BAP1 loss (hematoxylin-eosin, original magnifications ×100 [A and C] and ×200 [B]; original magnification ×100 [D]).*

Figure 12. *Mesothelioma, cytology preparation. Features of mesothelioma include (A) cell-in-cell arrangement and (B) a hump at the cell periphery (Papanicolaou, original magnification ×1000 [A and B]).*

Figure 13. *Well-differentiated papillary mesothelial tumor (hematoxylin-eosin, original magnification ×40).*

CYTOLOGIC DIAGNOSIS OF MESOTHELIOMA

Up to 90% of patients with diffuse pleural mesothelioma present with a pleural effusion. Consequently, cytology fluid specimens are often the first (and in patients who cannot tolerate additional procedures, the only) sample available for diagnosis.

Cytomorphology

The typical cytologic features of epithelioid mesothelioma were described more than 50 years ago and have been refined in numerous subsequent publications.[154–156] Mesothelioma can manifest cytologically as a highly cellular effusion with obvious nuclear atypia, numerous large tissue fragments and cell clusters, or as cellular fluid with single and clustered mesothelial cells exhibiting only subtle atypia, overlapping with reactive mesothelium. Cell-in-cell arrangements, a hump at the cell periphery, multinucleated cells, papillary groups with basement membrane cores, and orangeophilic cells are features concerning for mesothelioma (Figure 12, A and B). Sarcomatoid mesotheliomas generally do not shed malignant cells into effusions.

Ancillary Studies

As in tissue specimens, the diagnosis of mesothelioma in cytology specimens is a 2-step process in which both mesothelial lineage and malignancy must be established.[157–159] Immunocytochemistry plays an invaluable role in both steps and can be performed on smears or cell blocks, although use of cell blocks is preferable, as they undergo processing similar to formalin-fixed, paraffin-embedded tissue specimens, thereby enabling preparation of serial sections for immunostaining and/or molecular studies. Given that cell blocks can be prepared in various ways, it is important to recognize that differences in fixation can affect immunostaining results and to use appropriate controls.[53,54] When cell blocks are not prepared, the cell-transfer technique (in which a Papanicolaou-stained sample is divided into several pieces and transferred to multiple slides) can facilitate multiple immunocytochemical stains on limited materials.[160]

The same antibodies used to distinguish mesothelial from epithelial lineage in tissue samples (see Establishing Mesothelial Lineage above) can be applied to cytology specimens, provided they have been validated for this application in the responsible laboratory. As in tissue specimens, it is currently recommended to use 2 epithelial and 2 mesothelial markers, though claudin-4 immunocytochemistry can be used as the sole epithelial marker if well validated. When a cytology specimen comprises single cells or loose aggregates, the differential diagnosis may also include melanoma, lymphoma, sarcoma, germ cell, and other tumors, and the immunopanel should be tailored to the differential diagnosis.

BAP1 and MTAP immunocytochemistry, and *CDKN2A* FISH have been validated for use in cell block preparations (Supplemental Figure 18).[108,110,154,158,159,161,162] In distinction of mesothelioma from reactive mesothelial proliferation in pleural effusion cytology specimens, a recent meta-analysis of 65 studies found 100% specificity for *CDKN2A* homozygous deletion by FISH, and 99% specificity for both BAP1 loss and MTAP loss by immunocytochemistry. The same study found a diagnostic sensitivity of 83% for the combination of BAP1 immunocytochemistry and *CDKN2A* FISH.[163] FISH for *NF2* deletion is also reportedly specific for mesothelioma in effusion cytology, though not yet in widespread use.[120,164] Although previously viewed as potentially useful markers, it is now clear that positive staining for EMA, IMP-3, CD146, or GLUT1 alone is insufficient to diagnose a cytology specimen as malignant.

Limitations

The inability to assess stromal invasion and sarcomatous elements, coupled with the grim prognosis and expensive and toxic therapy associated with the diagnosis, has contributed to a general reluctance to render a primary definitive diagnosis of mesothelioma based solely on effusion cytology. The reported sensitivity of cytologic diagnosis for mesothelioma is 30% to 75%, though specificity is 99% to 100%.[157,165] Sensitivity is almost certainly lower for sarcomatoid mesothelioma, which does not typically shed cells in effusions. Although the epithelioid component of biphasic mesothelioma can shed mesothelioma cells into effusions, biphasic mesothelioma cannot be differentiated from epithelioid mesothelioma on cytology effusion. Additionally, cytology alone cannot distinguish invasive mesothelioma from MIS,[166] and correlation with clinical and radiographic findings is recommended in all cases. Architectural subtyping and grading of epithelioid mesothelioma also cannot be performed on cytology specimens.

Non–Effusion Cytology Specimens

The above discussion pertains principally to effusion cytology, which is by far the most common setting for a cytologic diagnosis of mesothelioma. Similar considerations apply to other types of cytology samples. Mesothelioma may rarely be diagnosed in sputum or bronchial washing, lavage, or brushing, and a few studies from the 1980s report use of transthoracic or endoscopic bronchial ultrasound-directed fine-needle aspiration biopsy (FNAB) for diagnosis of mesothelioma. Though rarely reported, definitive primary diagnosis of mesothelioma using these techniques is possible in the appropriate clinical and radiologic context. The cytomorphology in such cases resembles that of mesothelioma in effusions, with high cellularity and papillary clusters, though other features characteristic of mesothelioma in effusions (eg, cell-in-cell arrangements, multinucleated cells) are less commonly observed. Because FNAB directly samples a clinical mass lesion, sarcomatoid mesothelioma is more likely to be diagnosed in an FNAB specimen than in effusion cytology.

MORPHOLOGIC FEATURES OF OTHER PERITONEAL MESOTHELIAL LESIONS

Peritoneal Inclusion Cysts

The WHO Classification of Tumors of the female genital tract (which includes peritoneal mesothelial tumors) encourages the diagnostic term *peritoneal inclusion cyst* and discourages use of *multicystic mesothelioma* (and similar terms) to avoid confusion with (malignant) mesothelioma.[5] Peritoneal inclusion cyst(s) may comprise 1 or multiple cysts lined by bland mesothelial cells without significant stratification, papillary formations, or infiltration of soft tissues. Lesions can be unifocal or multifocal within the pelvis

and abdomen. Local recurrence rates as high as 50% have been reported in studies of florid multifocal lesions,[167] though a recent study including a more representative population of peritoneal inclusion cysts, as currently defined in the WHO, found a local recurrence rate of just 3%.[168] It remains unclear whether peritoneal inclusion cysts represent reactive or neoplastic lesions, though BAP1 and MTAP are universally retained.[169]

Well-Differentiated Papillary Mesothelial Tumor

Well-differentiated papillary mesothelial tumor (WDPMT) occurs principally in the peritoneum and is often an incidental surgical finding. Tumors are generally unifocal and small (<2 cm), though larger and/or multifocal examples are reported with otherwise classic morphology.[170] WDPMT is composed of slender papillae with hyalinized to myxoid cores lined by a single layer of bland mesothelial cells (Figure 13).[171] Mitoses are rare to absent. Infiltration of underlying soft tissue is absent by definition, though occasional WDPMTs show so-called invasive foci, characterized by confluent papillary growth and/or percolating mesothelial nests/cords within papillary stroma (ie, confined to the WDPMT).[172] Recurrent mutations in *TRAF7*, *CDC42*, *EHD1*, *ATM*, *FBXO10*, and *SH2D2A* have been reported.[173,174] *BAP1* and *CDKN2A* alterations are absent, with BAP1 and MTAP retained by immunohistochemistry.[169] Most (60%–95%) are positive for PAX8.[171,175]

"Invasive foci" and multifocality are associated with increased recurrence risk and should be reported when present. Malignant transformation is rare and can occur years or decades after original diagnosis. It is uncertain whether such cases represent true WDPMTs, versus MIS with WDPMT-like morphology and/or early epithelioid mesotheliomas with WDPMT-like foci.[176] BAP1 immunohistochemistry (and, if necessary, MTAP immunohistochemistry or *CDKN2A* FISH) should be performed on WDPMT-like lesions discovered during clinical workup for effusion or associated with multifocal or diffuse serosal involvement. BAP1 or MTAP loss supports a diagnosis of WDPMT-like mesothelioma or MIS, but retained staining does not exclude mesothelioma and requires multidisciplinary correlation.[148]

Adenomatoid Tumor

Adenomatoid tumors are small, circumscribed, nodular lesions, most often involving the uterus and fallopian tube, and rarely other peritoneal sites.[177,178] An association with immunosuppression has been noted.[177] Tumors comprise acini, cords, and nests of plump to flattened, bland mesothelial cells. Single cells may be noted, often with a signet ring appearance. Stringlike bridges characteristically span tumor lumina, which may contain hyaluronic acid–rich myxoid material. BAP1 and MTAP are retained.[179] *TRAF7* mutations have been reported in adenomatoid tumors at various sites.[177]

Unusual and Provisional Entities

Rare peritoneal mesothelial lesions show mixed features of peritoneal inclusion cyst, WDPMT, and adenomatoid tumor. The pathogenesis and prognosis of these hybrid lesions remain unclear.[171] Occasional noninvasive, morphologically bland, and unifocal or oligofocal nodular mesothelial proliferations defy easy classification. A provisional entity of "solid papillary mesothelial tumor" attempts to encompass some of these lesions, which appear to show indolent behavior.[180] In such cases, a descriptive diagnosis with recommendation for clinical and radiographic correlation with close follow-up is generally appropriate.

CONCLUSIONS

This article provides broad guidelines for diagnosis of mesothelioma, which, though uncommon, carries a grave prognosis and frequently has medicolegal implications. We emphasize that morphology remains the cornerstone for classification of mesothelial proliferations in both biopsy and resection specimens. Numerous prognostically and clinically significant morphologic features are discussed, and these should be routinely reported in the diagnostic report, whenever possible. Immunohistochemistry and molecular studies play a growing and evolving role in diagnosis and management of mesothelioma. Immunohistochemical panels are routinely applied to establish mesothelial lineage, distinguish mesothelioma from malignant mimics, and distinguish mesothelioma from reactive mesothelial proliferations. Specific immunopanels should be tailored to the clinical and morphologic differential, and immunostains should be carefully validated for optimal performance. Molecular studies, including FISH and targeted sequencing panels, are useful in challenging cases with nondiagnostic morphologic and immunophenotypic findings. These same principles apply to the cytologic diagnosis of mesothelioma, with recognition that cytology does not permit evaluation of stromal invasion, that tissue fixation protocols may impact immunostain performance in cytology preparations, and that sarcomatoid mesothelioma does not typically shed in effusions. Importantly, the pathologist must always correlate morphology and ancillary study results with clinical, radiographic, and operative findings. Despite (or perhaps in part because of) rapid evolution in the field of mesothelioma diagnosis, this remains a challenging and evolving area of surgical and cytopathology, and expert opinion should be sought in difficult cases, when needed.

This article has been endorsed by the Board of the International Mesothelioma Interest Group.

References

1. Husain AN, Colby TV, Ordóñez NG, et al. Guidelines for Pathologic Diagnosis of Malignant Mesothelioma 2017 Update of the Consensus Statement From the International Mesothelioma Interest Group. *Arch Pathol Lab Med*. 2018; 142(1):89–108. doi:10.5858/arpa.2017-0124-RA

2. Marchevsky AM, Khoor A, Walts AE, et al. Localized malignant mesothelioma, an unusual and poorly characterized neoplasm of serosal origin: best current evidence from the literature and the International Mesothelioma Panel. *Mod Pathol*. 2020;33(2):281–296. doi:10.1038/s41379-019-0352-3

3. Hung YP, Dong F, Dubuc AM, Dal Cin P, Bueno R, Chirieac LR. Molecular characterization of localized pleural mesothelioma. *Mod Pathol*. 2020;33(2): 271–280. doi:10.1038/s41379-019-0330-9

4. Sauter JL, Bueno R, Dacic S, et al. Diffuse pleural mesothelioma. In: *Thoracic Tumours*. 5th ed. Lyon, France: International Agency for Research on Cancer; 2021:204-219. *WHO Classification of Tumours*; vol 5.

5. Malpica A, Baker P, Cheung AN, Djordjevic B. Peritoneal inclusion cysts. In: *Female Genital Tumours*. 5th ed. Lyon, France: International Agency for Research on Cancer; 2020:202. *WHO Classification of Tumours*; vol 4.

6. Verma V, Ahern CA, Berlind CG, et al. Survival by histologic subtype of malignant pleural mesothelioma and the impact of surgical resection on overall survival. *Clin Lung Cancer*. 2018;19(6):e901–e912. doi:10.1016/j.cllc.2018.08.007

7. Chirieac LR, Hung YP, Foo WC, et al. Diagnostic value of biopsy sampling in predicting histology in patients with diffuse malignant pleural mesothelioma. *Cancer*. 2019;125(23):4164–4171. doi:10.1002/cncr.32416

8. Chapel DB, Schulte JJ, Absenger G, et al. Malignant peritoneal mesothelioma: prognostic significance of clinical and pathologic parameters and validation of a nuclear-grading system in a multi-institutional series of 225 cases. *Mod Pathol*. 2021;34(2):380–395. doi:10.1038/s41379-020-00688-4

9. Malpica A, Euscher ED, Marques-Piubelli ML, et al. Malignant mesothelioma of the peritoneum in women: a clinicopathologic study of 164 cases. *Am J Surg Pathol*. 2021;45(1):45–58. doi:10.1097/PAS.0000000000001545
10. Sauter JL, Dacic S, Galateau-Salle F, et al. The 2021 WHO Classification of Tumors of the Pleura: advances since the 2015 classification. *J Thorac Oncol*. 2022;17(5):608–622. doi:10.1016/j.jtho.2021.12.014
11. Nicholson AG, Sauter JL, Nowak AK, et al. EURACAN/IASLC proposals for updating the histologic classification of pleural mesothelioma: towards a more multidisciplinary approach. *J Thorac Oncol*. 2020;15(1):29–49. doi:10.1016/j.jtho.2019.08.2506
12. Rosen LE, Karrison T, Ananthanarayanan V, et al. Nuclear grade and necrosis predict prognosis in malignant epithelioid pleural mesothelioma: a multi-institutional study. *Mod Pathol*. 2018;31(4):598–606. doi:10.1038/modpathol.2017.170
13. Alchami FS, Attanoos RL, Bamber AR. Myxoid variant epithelioid pleural mesothelioma defines a favourable prognosis group: an analysis of 191 patients with pleural malignant mesothelioma. *J Clin Pathol*. 2017;70(2):179–182. doi:10.1136/jclinpath-2016-203993
14. Shia J, Qin J, Erlandson RA, et al. Malignant mesothelioma with a pronounced myxoid stroma: a clinical and pathological evaluation of 19 cases. *Virchows Arch*. 2005;447(5):828–834. doi:10.1007/s00428-005-0035-y
15. Ordóñez NG. Mesothelioma with rhabdoid features: an ultrastructural and immunohistochemical study of 10 cases. *Mod Pathol*. 2006;19(3):373–383. doi:10.1038/modpathol.3800543
16. Kadota K, Suzuki K, Sima CS, Rusch VW, Adusumilli PS, Travis WD. Pleomorphic epithelioid diffuse malignant pleural mesothelioma: a clinicopathological review and conceptual proposal to reclassify as biphasic or sarcomatoid mesothelioma. *J Thorac Oncol*. 2011;6(5):896–904. doi:10.1097/JTO.0b013e318211127a
17. Ordóñez NG. Pleomorphic mesothelioma: report of 10 cases. *Mod Pathol*. 2012;25(7):1011–1022. doi:10.1038/modpathol.2012.39
18. Roy S, Galateau-Sallé F, Le Stang N, et al. Molecular characterization of pleomorphic mesothelioma: a multi-institutional study. *Mod Pathol*. 2022;35(1):82–86. doi:10.1038/s41379-021-00900-z
19. Galateau-Sallé F, Attanoos R, Gibbs AR, et al. Lymphohistiocytoid variant of malignant mesothelioma of the pleura: a series of 22 cases. *Am J Surg Pathol*. 2007;31(5):711–716. doi:10.1097/PAS.0b013e31802baad7
20. Ordóñez NG. Mesothelioma with clear cell features: an ultrastructural and immunohistochemical study of 20 cases. *Hum Pathol*. 2005;36(5):465–473. doi:10.1016/j.humpath.2005.02.014
21. Ordóñez NG. Deciduoid mesothelioma: report of 21 cases with review of the literature. *Mod Pathol*. 2012;25(11):1481–1495. doi:10.1038/modpathol.2012.105
22. Ordóñez NG. Mesothelioma with signet-ring cell features: report of 23 cases. *Mod Pathol*. 2013;26(3):370–384. doi:10.1038/modpathol.2012.172
23. Ordóñez NG. Mesotheliomas with small cell features: report of eight cases. *Mod Pathol*. 2012;25(5):689–698. doi:10.1038/modpathol.2011.202
24. Klebe S, Brownlee NA, Mahar A, et al. Sarcomatoid mesothelioma: a clinical-pathologic correlation of 326 cases. *Mod Pathol*. 2010;23(3):470–479. doi:10.1038/modpathol.2009.180
25. Klebe S, Mahar A, Henderson DW, Roggli VL. Malignant mesothelioma with heterologous elements: clinicopathological correlation of 27 cases and literature review. *Mod Pathol*. 2008;21(9):1084–1094. doi:10.1038/modpathol.2008.125
26. Zhang YZ, Brambilla C, Molyneaux PL, et al. Utility of nuclear grading system in epithelioid malignant pleural mesothelioma in biopsy-heavy setting: an external validation study of 563 cases. *Am J Surg Pathol*. 2020;44(3):347–356. doi:10.1097/PAS.0000000000001416
27. Hashimoto K, Okuma Y, Hosomi Y, Hishima T. Malignant mesothelioma of the pleura with desmoplastic histology: a case series and literature review. *BMC Cancer*. 2016;16(1):718. doi:10.1186/s12885-016-2745-8
28. Dacic S, Le Stang N, Husain A, et al. Interobserver variation in the assessment of the sarcomatoid and transitional components in biphasic mesotheliomas. *Mod Pathol*. 2020;33(2):255–262. doi:10.1038/s41379-019-0320-y
29. Galateau Salle F, Le Stang N, Tirode F, et al. Comprehensive molecular and pathologic evaluation of transitional mesothelioma assisted by deep learning approach: a multi-institutional study of the International Mesothelioma Panel from the MESOPATH Reference Center. *J Thorac Oncol*. 2020;15(6):1037–1053. doi:10.1016/j.jtho.2020.01.025
30. Schulte JJ, Chapel DB, Attanoos R, et al. Comparison of nuclear grade, necrosis, and histologic subtype between biopsy and resection in pleural malignant mesothelioma: an international multi-institutional analysis. *Am J Clin Pathol*. 2021;156(6):989–999. doi:10.1093/ajcp/aqab054
31. Borczuk AC, Taub RN, Hesdorffer M, et al. P16 loss and mitotic activity predict poor survival in patients with peritoneal malignant mesothelioma. *Clin Cancer Res*. 2005;11(9):3303–3308. doi:10.1158/1078-0432.CCR-04-1884
32. Sugarbaker PH, Welch LS, Mohamed F, Glehen O. A review of peritoneal mesothelioma at the Washington Cancer Institute. *Surg Oncol Clin N Am*. 2003;12(3):605–621, xi. doi:10.1016/s1055-3207(03)00045-0
33. Vigneswaran WT, Kircheva DY, Ananthanarayanan V, et al. Amount of epithelioid differentiation is a predictor of survival in malignant pleural mesothelioma. *Ann Thorac Surg*. 2017;103(3):962–966. doi:10.1016/j.athoracsur.2016.08.063
34. Galateau Salle F, Le Stang N, Nicholson AG, et al. New insights on diagnostic reproducibility of biphasic mesotheliomas: a multi-institutional evaluation by the International Mesothelioma Panel from the MESOPATH Reference Center. *J Thorac Oncol*. 2018;13(8):1189–1203. doi:10.1016/j.jtho.2018.04.023
35. Brcic L, Vlacic G, Quehenberger F, Kern I. Reproducibility of malignant pleural mesothelioma histopathologic subtyping. *Arch Pathol Lab Med*. 2018;142(6):747–752. doi:10.5858/arpa.2017-0295-OA
36. Hmeljak J, Sanchez-Vega F, Hoadley KA, et al. Integrative molecular characterization of malignant pleural mesothelioma. *Cancer Discov*. 2018;8(12):1548–1565. doi:10.1158/2159-8290.CD-18-0804
37. Bueno R, Stawiski EW, Goldstein LD, et al. Comprehensive genomic analysis of malignant pleural mesothelioma identifies recurrent mutations, gene fusions and splicing alterations. *Nat Genet*. 2016;48(4):407–416. doi:10.1038/ng.3520
38. Ren H, Rassekh SR, Lacson A, et al. Malignant mesothelioma with EWSR1-ATF1 fusion in two adolescent male patients. *Pediatr Dev Pathol*. 2021;24(6):570–574. doi:10.1177/10935266211021222
39. Argani P, Harvey I, Nielsen GP, et al. EWSR1/FUS-CREB fusions define a distinctive malignant epithelioid neoplasm with predilection for mesothelial--lined cavities. *Mod Pathol*. 2020;33(11):2233–2243. doi:10.1038/s41379-020-0646-5
40. Hung YP, Dong F, Watkins JC, et al. Identification of ALK rearrangements in malignant peritoneal mesothelioma. *JAMA Oncol*. 2018;4(2):235–238. doi:10.1001/jamaoncol.2017.2918
41. Dermawan JK, Torrence D, Lee CH, et al. EWSR1::YY1 fusion positive peritoneal epithelioid mesothelioma harbors mesothelioma epigenetic signature: report of 3 cases in support of an emerging entity. *Genes Chromosomes Cancer*. 2022;61(10):592–602. doi:10.1002/gcc.23074
42. Hung YP, Dong F, Torre M, Crum CP, Bueno R, Chirieac LR. Molecular characterization of diffuse malignant peritoneal mesothelioma. *Mod Pathol*. 2020;33(11):2269–2279. doi:10.1038/s41379-020-0588-y
43. Salvi S, Varesano S, Boccardo S, et al. FISH analysis of crizotinib target genes ROS1/ALK/MET in malignant mesothelioma. *J Thorac Oncol*. 2017;12(8):e116–e118. doi:10.1016/j.jtho.2017.03.015
44. Leal JL, Peters G, Szaumkessel M, et al. NTRK and ALK rearrangements in malignant pleural mesothelioma, pulmonary neuroendocrine tumours and non--small cell lung cancer. *Lung Cancer*. 2020;146:154–159. doi:10.1016/j.lungcan.2020.05.019
45. Carbone M, Harbour JW, Brugarolas J, et al. biological mechanisms and clinical significance of BAP1 mutations in human cancer. *Cancer Discov*. 2020;10(8):1103–1120. doi:10.1158/2159-8290.CD-19-1220
46. Leblay N, Leprêtre F, Le Stang N, et al. BAP1 is altered by copy number loss, mutation, and/or loss of protein expression in more than 70% of malignant peritoneal mesotheliomas. *J Thorac Oncol*. 2017;12(4):724–733. doi:10.1016/j.jtho.2016.12.019
47. Illei PB, Rusch VW, Zakowski MF, Ladanyi M. Homozygous deletion of CDKN2A and codeletion of the methylthioadenosine phosphorylase gene in the majority of pleural mesotheliomas. *Clin Cancer Res*. 2003;9(6):2108–2113.
48. Chapel DB, Hornick JL, Barlow J, Bueno R, Sholl LM. Clinical and molecular validation of BAP1, MTAP, P53, and Merlin immunohistochemistry in diagnosis of pleural mesothelioma. *Mod Pathol*. 2022;35(10):1383–1397. doi:10.1038/s41379-022-01081-z
49. Chapel DB, Dubuc AM, Hornick JL, Sholl LM. Correlation of methylthioadenosine phosphorylase (MTAP) protein expression with MTAP and CDKN2A copy number in malignant pleural mesothelioma. *Histopathology*. 2021;78(7):1032–1042. doi:10.1111/his.14324
50. Petrilli AM, Fernández-Valle C. Role of Merlin/NF2 inactivation in tumor biology. *Oncogene*. 2016;35(5):537–548. doi:10.1038/onc.2015.125
51. Meiller C, Montagne F, Hirsch TZ, et al. Multi-site tumor sampling highlights molecular intra-tumor heterogeneity in malignant pleural mesothelioma. *Genome Med*. 2021;13(1):113. doi:10.1186/s13073-021-00931-w
52. Chirieac LR, Pinkus GS, Pinkus JL, Godleski J, Sugarbaker DJ, Corson JM. The immunohistochemical characterization of sarcomatoid malignant mesothelioma of the pleura. *Am J Cancer Res*. 2011;1(1):14–24.
53. Buonocore DJ, Konno F, Jungbluth AA, et al. CytoLyt fixation significantly inhibits MIB1 immunoreactivity whereas alternative Ki-67 clone 30-9 is not susceptible to the inhibition: critical diagnostic implications. *Cancer Cytopathol*. 2019;127(10):643–649. doi:10.1002/cncy.22170
54. Sauter JL, Grogg KL, Vrana JA, Law ME, Halvorson JL, Henry MR. Young investigator challenge: validation and optimization of immunohistochemistry protocols for use on cellient cell block specimens. *Cancer Cytopathol*. 2016;124(2):89–100. doi:10.1002/cncy.21660
55. Fitzgibbons PL, Bradley LA, Fatheree LA, et al. Principles of analytic validation of immunohistochemical assays: guideline from the College of American Pathologists Pathology and Laboratory Quality Center. *Arch Pathol Lab Med*. 2014;138(11):1432–1443. doi:10.5858/arpa.2013-0610-CP
56. Chapel DB, Schulte JJ, Husain AN, Krausz T. Application of immunohistochemistry in diagnosis and management of malignant mesothelioma. *Transl Lung Cancer Res*. 2020;9(suppl 1):S3–S27. doi:10.21037/tlcr.2019.11.29
57. Chapel DB, Vivero M, Sholl LM. Mesothelioma. In: *Practical Pulmonary Pathology*. Elsevier; 2024;755–792.
58. Churg A, Naso JR. Hypothesis: HEG1 and claudin-4 staining will allow a diagnosis of epithelioid and biphasic mesothelioma versus non-small-cell lung carcinoma with only two stains in most cases. *Histopathology*. 2023;82(3):385–392. doi:10.1111/his.14783

59. Naso JR, Churg A. Claudin-4 shows superior specificity for mesothelioma vs non-small-cell lung carcinoma compared with MOC-31 and Ber-EP4. *Hum Pathol*. 2020;100:10–14. doi:10.1016/j.humpath.2020.04.005

60. Hiroshima K, Wu D, Koh E, et al. Membranous HEG1 expression is a useful marker in the differential diagnosis of epithelioid and biphasic malignant mesothelioma versus carcinomas. *Pathol Int*. 2021;71(9):604–613. doi:10.1111/pin.13140

61. Naso JR, Tsuji S, Churg A. HEG1 is a highly specific and sensitive marker of epithelioid malignant mesothelioma. *Am J Surg Pathol*. 2020;44(8):1143–1148. doi:10.1097/PAS.0000000000001469

62. Patel A, Borczuk AC, Siddiqui MT. Utility of Claudin-4 versus BerEP4 and B72.3 in pleural fluids with metastatic lung adenocarcinoma. *J Am Soc Cytopathol*. 2020;9(3):146–151. doi:10.1016/j.jasc.2019.12.003

63. Bishop JA, Sharma R, Illei PB. Napsin A and thyroid transcription factor-1 expression in carcinomas of the lung, breast, pancreas, colon, kidney, thyroid, and malignant mesothelioma. *Hum Pathol*. 2010;41(1):20–25. doi:10.1016/j.humpath.2009.06.014

64. Klebe S, Swalling A, Jonavicius L, Henderson DW. An immunohistochemical comparison of two TTF-1 monoclonal antibodies in atypical squamous lesions and sarcomatoid carcinoma of the lung, and pleural malignant mesothelioma. *J Clin Pathol*. 2016;69(2):136–141. doi:10.1136/jclinpath-2015-203184

65. Ordóñez NG. The diagnostic utility of immunohistochemistry in distinguishing between epithelioid mesotheliomas and squamous carcinomas of the lung: a comparative study. *Mod Pathol*. 2006;19(3):417–428. doi:10.1038/modpathol.3800544

66. Ordóñez NG. Value of claudin-4 immunostaining in the diagnosis of mesothelioma. *Am J Clin Pathol*. 2013;139(5):611–619. doi:10.1309/AJCP0B3YJBXWXJII

67. Tatsumori T, Tsuta K, Masai K, et al. p40 is the best marker for diagnosing pulmonary squamous cell carcinoma: comparison with p63, cytokeratin 5/6, desmocollin-3, and sox2. *Appl Immunohistochem Mol Morphol*. 2014;22(5):377–382. doi:10.1097/PAI.0b013e3182980544

68. Mawas AS, Amatya VJ, Kushitani K, et al. MUC4 immunohistochemistry is useful in distinguishing epithelioid mesothelioma from adenocarcinoma and squamous cell carcinoma of the lung. *Sci Rep*. 2018;8(1):134. doi:10.1038/s41598-017-18545-x

69. Kushitani K, Amatya VJ, Okada Y, et al. Utility and pitfalls of immunohistochemistry in the differential diagnosis between epithelioid mesothelioma and poorly differentiated lung squamous cell carcinoma. *Histopathology*. 2017;70(3):375–384. doi:10.1111/his.13073

70. Pelosi G, Fabbri A, Bianchi F, et al. ΔNp63 (p40) and thyroid transcription factor-1 immunoreactivity on small biopsies or cellblocks for typing non-small cell lung cancer: a novel two-hit, sparing-material approach. *J Thorac Oncol*. 2012;7(2):281–290. doi:10.1097/JTO.0b013e31823815d3

71. Ordóñez NG, Sahin AA. Diagnostic utility of immunohistochemistry in distinguishing between epithelioid pleural mesotheliomas and breast carcinomas: a comparative study. *Hum Pathol*. 2014;45(7):1529–1540. doi:10.1016/j.humpath.2014.03.006

72. Taliano RJ, Lu S, Singh K, et al. Calretinin expression in high-grade invasive ductal carcinoma of the breast is associated with basal-like subtype and unfavorable prognosis. *Hum Pathol*. 2013;44(12):2743–2750. doi:10.1016/j.humpath.2013.07.021

73. Duhig EE, Kalpakos L, Yang IA, Clarke BE. Mesothelial markers in high--grade breast carcinoma. *Histopathology*. 2011;59(5):957–964. doi:10.1111/j.1365-2559.2011.04036.x

74. Miettinen M, McCue PA, Sarlomo-Rikala M, et al. GATA3: a multispecific but potentially useful marker in surgical pathology: a systematic analysis of 2500 epithelial and nonepithelial tumors. *Am J Surg Pathol*. 2014;38(1):13–22. doi:10.1097/PAS.0b013e3182a0218f

75. Ordóñez NG. The diagnostic utility of immunohistochemistry in distinguishing between mesothelioma and renal cell carcinoma: a comparative study. *Hum Pathol*. 2004;35(6):697–710. doi:10.1016/j.humpath.2003.11.013

76. Ordóñez NG. Value of PAX8, PAX2, napsin A, carbonic anhydrase IX, and claudin-4 immunostaining in distinguishing pleural epithelioid mesothelioma from metastatic renal cell carcinoma. *Mod Pathol*. 2013;26(8):1132–1143. doi:10.1038/modpathol.2013.34

77. Laury AR, Perets R, Piao H, et al. A comprehensive analysis of PAX8 expression in human epithelial tumors. *Am J Surg Pathol*. 2011;35(6):816–826. doi:10.1097/PAS.0b013e318216c112

78. Ordóñez NG. Value of PAX8, PAX2, claudin-4, and h-caldesmon immunostaining in distinguishing peritoneal epithelioid mesotheliomas from serous carcinomas. *Mod Pathol*. 2013;26(4):553–562. doi:10.1038/modpathol.2012.200

79. Chapel DB, Husain AN, Krausz T, McGregor SM. PAX8 expression in a subset of malignant peritoneal mesotheliomas and benign mesothelium has diagnostic implications in the differential diagnosis of ovarian serous carcinoma. *Am J Surg Pathol*. 2017;41(12):1675–1682. doi:10.1097/PAS.0000000000000935

80. Butnor KJ, Nicholson AG, Allred DC, et al. Expression of renal cell carcinoma-associated markers erythropoietin, CD10, and renal cell carcinoma marker in diffuse malignant mesothelioma and metastatic renal cell carcinoma. *Arch Pathol Lab Med*. 2006;130(6):823–827. doi:10.5858/2006-130-823-EORCCM

81. Ordóñez NG. Value of immunohistochemistry in distinguishing peritoneal mesothelioma from serous carcinoma of the ovary and peritoneum: a review and update. *Adv Anat Pathol*. 2006;13(1):16–25. doi:10.1097/01.pap.0000201832.15591.1d

82. Tandon RT, Jimenez-Cortez Y, Taub R, Borczuk AC. Immunohistochemistry in peritoneal mesothelioma: a single-center experience of 244 cases. *Arch Pathol Lab Med*. 2018;142(2):236–242. doi:10.5858/arpa.2017-0092-OA

83. Offin M, Yang SR, Egger J, et al. Molecular characterization of peritoneal mesotheliomas. *J Thorac Oncol*. 2022;17(3):455–460. doi:10.1016/j.jtho.2021.09.012

84. Ordóñez NG. Application of immunohistochemistry in the diagnosis of epithelioid mesothelioma: a review and update. *Hum Pathol*. 2013;44(1):1–19. doi:10.1016/j.humpath.2012.05.014

85. Bonk S, Kluth M, Hube-Magg C, et al. Prognostic and diagnostic role of PSA immunohistochemistry: a tissue microarray study on 21,000 normal and cancerous tissues. *Oncotarget*. 2019;10(52):5439–5453. doi:10.18632/oncotarget.27145

86. Lin F, Shi J, Zhu S, et al. Cadherin-17 and SATB2 are sensitive and specific immunomarkers for medullary carcinoma of the large intestine. *Arch Pathol Lab Med*. 2014;138(8):1015–1026. doi:10.5858/arpa.2013-0452-OA

87. Ordóñez NG. D2-40 and podoplanin are highly specific and sensitive immunohistochemical markers of epithelioid malignant mesothelioma. *Hum Pathol*. 2005;36(4):372–380. doi:10.1016/j.humpath.2005.01.019

88. Hinterberger M, Reineke T, Storz M, Weder W, Vogt P, Moch H. D2-40 and calretinin—a tissue microarray analysis of 341 malignant mesotheliomas with emphasis on sarcomatoid differentiation. *Mod Pathol*. 2007;20(2):248–255. doi:10.1038/modpathol.3800736

89. Attanoos RL, Dojcinov SD, Webb R, Gibbs AR. Anti-mesothelial markers in sarcomatoid mesothelioma and other spindle cell neoplasms. *Histopathology*. 2000;37(3):224–231. doi:10.1046/j.1365-2559.2000.00981.x

90. Terra SBSP, Roden AC, Aubry MC, Yi ESJ, Boland JM. Utility of immunohistochemistry for MUC4 and GATA3 to aid in the distinction of pleural sarcomatoid mesothelioma from pulmonary sarcomatoid carcinoma. *Arch Pathol Lab Med*. 2021;145(2):208–213. doi:10.5858/arpa.2019-0647-OA

91. Berg KB, Churg A. GATA3 Immunohistochemistry for distinguishing sarcomatoid and desmoplastic mesothelioma from sarcomatoid carcinoma of the lung. *Am J Surg Pathol*. 2017;41(9):1221–1225. doi:10.1097/PAS.0000000000000825

92. Prabhakaran S, Hocking A, Kim C, Hussey M, Klebe S. The potential utility of GATA binding protein 3 for diagnosis of malignant pleural mesotheliomas. *Hum Pathol*. 2020;105:1–8. doi:10.1016/j.humpath.2020.08.005

93. Chang A, Brimo F, Montgomery EA, Epstein JI. Use of PAX8 and GATA3 in diagnosing sarcomatoid renal cell carcinoma and sarcomatoid urothelial carcinoma. *Hum Pathol*. 2013;44(8):1563–1568. doi:10.1016/j.humpath.2012.12.012

94. Baranov E, McBride MJ, Bellizzi AM, et al. A novel SS18-SSX fusion-specific antibody for the diagnosis of synovial sarcoma. *Am J Surg Pathol*. 2020;44(7):922–933. doi:10.1097/PAS.0000000000001447

95. Mayall FG, Goddard H, Gibbs AR. The diagnostic implications of variable cytokeratin expression in mesotheliomas. *J Pathol*. 1993;170(2):165–168. doi:10.1002/path.1711700211

96. Lucas DR, Pass HI, Madan SK, et al. Sarcomatoid mesothelioma and its histological mimics: a comparative immunohistochemical study. *Histopathology*. 2003;42(3):270–279. doi:10.1046/j.1365-2559.2003.01583.x

97. Miettinen M, Limon J, Niezabitowski A, Lasota J. Calretinin and other mesothelioma markers in synovial sarcoma: analysis of antigenic similarities and differences with malignant mesothelioma. *Am J Surg Pathol*. 2001;25(5):610–617. doi:10.1097/00000478-200105000-00007

98. Kung IT, Thallas V, Spencer EJ, Wilson SM. Expression of muscle actins in diffuse mesotheliomas. *Hum Pathol*. 1995;26(5):565–570. doi:10.1016/0046-8177(95)90254-6

99. Trupiano JK, Geisinger KR, Willingham MC, et al. Diffuse malignant mesothelioma of the peritoneum and pleura, analysis of markers. *Mod Pathol*. 2004;17(4):476–481. doi:10.1038/modpathol.3800067

100. Hammar SP, Bockus DE, Remington FL, Rohrbach KA. Mucin-positive epithelial mesotheliomas: a histochemical, immunohistochemical, and ultrastructural comparison with mucin-producing pulmonary adenocarcinomas. *Ultrastruct Pathol*. 1996;20(4):293–325. doi:10.3109/01913129609016331

101. Hammar SP. Macroscopic, histologic, histochemical, immunohistochemical, and ultrastructural features of mesothelioma. *Ultrastruct Pathol*. 2006;30(1):3–17. doi:10.1080/01913120500313143

102. Dardick I, Al-Jabi M, McCaughey WT, Srigley JR, van Nostrand AW, Ritchie AC. Ultrastructure of poorly differentiated diffuse epithelial mesotheliomas. *Ultrastruct Pathol*. 1984;7(2-3):151–160. doi:10.3109/01913128409141472

103. Dardick I, Jabi M, McCaughey WT, Deodhare S, van Nostrand AW, Srigley JR. Diffuse epithelial mesothelioma: a review of the ultrastructural spectrum. *Ultrastruct Pathol*. 1987;11(5-6):503–533. doi:10.3109/01913128709048446

104. Churg A, Colby TV, Cagle P, et al. The separation of benign and malignant mesothelial proliferations. *Am J Surg Pathol*. 2000;24(9):1183–1200. doi:10.1097/00000478-200009000-00001

105. Churg A, Cagle P, Colby TV, et al. The fake fat phenomenon in organizing pleuritis: a source of confusion with desmoplastic malignant mesotheliomas. *Am J Surg Pathol*. 2011;35(12):1823–1829. doi:10.1097/PAS.0b013e31822a2481

106. Churg A, Sheffield BS, Galateau-Salle F. New markers for separating benign from malignant mesothelial proliferations: are we there yet? *Arch Pathol Lab Med*. 2016;140(4):318–321. doi:10.5858/arpa.2015-0240-SA

107. Hwang HC, Pyott S, Rodriguez S, et al. BAP1 immunohistochemistry and p16 FISH in the diagnosis of sarcomatous and desmoplastic mesotheliomas. *Am J Surg Pathol*. 2016;40(5):714–718. doi:10.1097/PAS.0000000000000616

108. Hwang HC, Sheffield BS, Rodriguez S, et al. Utility of BAP1 immunohistochemistry and p16 (CDKN2A) FISH in the diagnosis of malignant mesothelioma in effusion cytology specimens. *Am J Surg Pathol*. 2016;40(1):120–126. doi:10.1097/PAS.0000000000000529

109. Hida T, Hamasaki M, Matsumoto S, et al. BAP1 immunohistochemistry and p16 FISH results in combination provide higher confidence in malignant pleural mesothelioma diagnosis: ROC analysis of the two tests. *Pathol Int*. 2016;66(10):563–570. doi:10.1111/pin.12453

110. Walts AE, Hiroshima K, McGregor SM, Wu D, Husain AN, Marchevsky AM. BAP1 immunostain and CDKN2A (p16) FISH analysis: clinical applicability for the diagnosis of malignant mesothelioma in effusions. *Diagn Cytopathol*. 2016;44(7):599–606. doi:10.1002/dc.23491

111. Hida T, Hamasaki M, Matsumoto S, et al. Immunohistochemical detection of MTAP and BAP1 protein loss for mesothelioma diagnosis: comparison with 9p21 FISH and BAP1 immunohistochemistry. *Lung Cancer*. 2017;104:98–105. doi:10.1016/j.lungcan.2016.12.017

112. Chapel DB, Schulte JJ, Berg K, et al. MTAP immunohistochemistry is an accurate and reproducible surrogate for CDKN2A fluorescence in situ hybridization in diagnosis of malignant pleural mesothelioma. *Mod Pathol*. 2020;33(2):245–254. doi:10.1038/s41379-019-0310-0

113. Churg A, Naso JR. The separation of benign and malignant mesothelial proliferations: new markers and how to use them. *Am J Surg Pathol*. 2020;44(11):e100–e112. doi:10.1097/PAS.0000000000001565

114. McGregor SM, McElherne J, Minor A, et al. BAP1 immunohistochemistry has limited prognostic utility as a complement of CDKN2A (p16) fluorescence in situ hybridization in malignant pleural mesothelioma. *Hum Pathol*. 2017;60:86–94. doi:10.1016/j.humpath.2016.09.026

115. Kinoshita Y, Hamasaki M, Yoshimura M, et al. A combination of MTAP and BAP1 immunohistochemistry is effective for distinguishing sarcomatoid mesothelioma from fibrous pleuritis. *Lung Cancer*. 2018;125:198–204. doi:10.1016/j.lungcan.2018.09.019

116. Sa-Ngiamwibool P, Hamasaki M, Kinoshita Y, et al. Challenges and limitation of MTAP immunohistochemistry in diagnosing desmoplastic mesothelioma/sarcomatoid pleural mesothelioma with desmoplastic features. *Ann Diagn Pathol*. 2022;60:152004. doi:10.1016/j.anndiagpath.2022.152004

117. Andrici J, Jung J, Sheen A, et al. Loss of BAP1 expression is very rare in peritoneal and gynecologic serous adenocarcinomas and can be useful in the differential diagnosis with abdominal mesothelioma. *Hum Pathol*. 2016;51:9–15. doi:10.1016/j.humpath.2015.12.012

118. Andrici J, Parkhill TR, Jung J, et al. Loss of expression of BAP1 is very rare in non-small cell lung carcinoma. *Pathology*. 2016;48(4):336–340. doi:10.1016/j.pathol.2016.03.005

119. Naso JR, Tessier-Cloutier B, Senz J, Huntsman DG, Churg A. Significance of p53 immunostaining in mesothelial proliferations and correlation with TP53 mutation status. *Mod Pathol*. 2022;35(1):77–81. doi:10.1038/s41379-021-00920-9

120. Kinoshita Y, Hamasaki M, Yoshimura M, Matsumoto S, Iwasaki A, Nabeshima K. Hemizygous loss of NF2 detected by fluorescence in situ hybridization is useful for the diagnosis of malignant pleural mesothelioma. *Mod Pathol*. 2020;33(2):235–244. doi:10.1038/s41379-019-0309-6

121. Martin SD, Cheung S, Churg A. Immunohistochemical demonstration of Merlin/NF2 loss in mesothelioma. *Mod Pathol*. 2023;36(1):100036. doi:10.1016/j.modpat.2022.100036

122. Wu D, Hiroshima K, Yusa T, et al. Usefulness of p16/CDKN2A fluorescence in situ hybridization and BAP1 immunohistochemistry for the diagnosis of biphasic mesothelioma. *Ann Diagn Pathol*. 2017;26:31–37. doi:10.1016/j.anndiagpath.2016.10.010

123. Righi L, Duregon E, Vatrano S, et al. BRCA1-associated protein 1 (BAP1) immunohistochemical expression as a diagnostic tool in malignant pleural mesothelioma classification: a large retrospective study. *J Thorac Oncol*. 2016;11(11):2006–2017. doi:10.1016/j.jtho.2016.06.020

124. McGregor SM, Dunning R, Hyjek E, Vigneswaran W, Husain AN, Krausz T. BAP1 facilitates diagnostic objectivity, classification, and prognostication in malignant pleural mesothelioma. *Hum Pathol*. 2015;46(11):1670–1678. doi:10.1016/j.humpath.2015.06.024

125. Klebe S, Brcic L, Galateau Salle F, et al. *Mesothelioma in the Pleura, Pericardium and Peritoneum*. 3rd ed. https://www.iccr-cancer.org/datasets/published-datasets/thorax/mesothelioma/ Accessed April 3, 2023.

126. Rusch VW, Chansky K, Nowak AK, et al. Malignant pleural mesothelioma. In: *AJCC Cancer Staging Manual*. 8th ed. Springer; 2017:457-468.

127. Meyerhoff RR, Yang CFJ, Speicher PJ, et al. Impact of mesothelioma histologic subtype on outcomes in the Surveillance, Epidemiology, and End Results database. *J Surg Res*. 2015;196(1):23–32. doi:10.1016/j.jss.2015.01.043

128. Kadota K, Suzuki K, Colovos C, et al. A nuclear grading system is a strong predictor of survival in epitheloid diffuse malignant pleural mesothelioma. *Mod Pathol*. 2012;25(2):260–271. doi:10.1038/modpathol.2011.146

129. Jean D, Daubriac J, Le Pimpec-Barthes F, Galateau-Salle F, Jaurand MC. Molecular changes in mesothelioma with an impact on prognosis and treatment. *Arch Pathol Lab Med*. 2012;136(3):277–293. doi:10.5858/arpa.2011-0215-RA

130. Singhi AD, Krasinskas AM, Choudry HA, et al. The prognostic significance of BAP1, NF2, and CDKN2A in malignant peritoneal mesothelioma. *Mod Pathol*. 2016;29(1):14–24. doi:10.1038/modpathol.2015.121

131. Baumann F, Flores E, Napolitano A, et al. Mesothelioma patients with germline BAP1 mutations have 7-fold improved long-term survival. *Carcinogenesis*. 2015;36(1):76–81. doi:10.1093/carcin/bgu227

132. Hassan R, Morrow B, Thomas A, et al. Inherited predisposition to malignant mesothelioma and overall survival following platinum chemotherapy. *Proc Natl Acad Sci U S A*. 2019;116(18):9008–9013. doi:10.1073/pnas.1821510116

133. Panou V, Gadiraju M, Wolin A, et al. Frequency of germline mutations in cancer susceptibility genes in malignant mesothelioma. *J Clin Oncol*. 2018;36(28):2863–2871. doi:10.1200/JCO.2018.78.5204

134. Carbone M, Pass HI, Ak G, et al. Medical and surgical care of patients with mesothelioma and their relatives carrying germline BAP1 mutations. *J Thorac Oncol*. 2022;17(7):873–889. doi:10.1016/j.jtho.2022.03.014

135. Pastorino S, Yoshikawa Y, Pass HI, et al. A subset of mesotheliomas with improved survival occurring in carriers of BAP1 and other germline mutations. *J Clin Oncol*. 2018;36(35):JCO2018790352. doi:10.1200/JCO.2018.79.0352

136. Hiltbrunner S, Mannarino L, Kirschner MB, et al. Tumor immune microenvironment and genetic alterations in mesothelioma. *Front Oncol*. 2021;11:660039. doi:10.3389/fonc.2021.660039

137. Baas P, Scherpereel A, Nowak AK, et al. First-line nivolumab plus ipilimumab in unresectable malignant pleural mesothelioma (CheckMate 743): a multicentre, randomised, open-label, phase 3 trial. *Lancet*. 2021;397(10272):375–386. doi:10.1016/S0140-6736(20)32714-8

138. Muller S, Victoria Lai W, Adusumilli PS, et al. V-domain Ig-containing suppressor of T-cell activation (VISTA), a potentially targetable immune checkpoint molecule, is highly expressed in epithelioid malignant pleural mesothelioma. *Mod Pathol*. 2020;33(2):303–311. doi:10.1038/s41379-019-0364-z

139. Combaz-Lair C, Galateau-Sallé F, McLeer-Florin A, et al. Immune biomarkers PD-1/PD-L1 and TLR3 in malignant pleural mesotheliomas. *Hum Pathol*. 2016;52:9–18. doi:10.1016/j.humpath.2016.01.010

140. Chapel DB, Stewart R, Furtado LV, Husain AN, Krausz T, Deftereos G. Tumor PD-L1 expression in malignant pleural and peritoneal mesothelioma by Dako PD-L1 22C3 pharmDx and Dako PD-L1 28-8 pharmDx assays. *Hum Pathol*. 2019;87:11–17. doi:10.1016/j.humpath.2019.02.001

141. Loharamtaweethong K, Puripat N, Aoonjai N, Sutepvarnon A, Bandidwattanawong C. Anaplastic lymphoma kinase (ALK) translocation in paediatric malignant peritoneal mesothelioma: a case report of novel ALK-related tumour spectrum. *Histopathology*. 2016;68(4):603–607. doi:10.1111/his.12779

142. Argani P, Lian DWQ, Agaimy A, et al. Pediatric mesothelioma with ALK fusions: a molecular and pathologic study of 5 cases. *Am J Surg Pathol*. 2021;45(5):653–661. doi:10.1097/PAS.0000000000001656

143. Rüschoff JH, Gradhand E, Kahraman A, et al. STRN -ALK rearranged malignant peritoneal mesothelioma with dramatic response following ceritinib treatment. *JCO Precis Oncol*. 2019;3:PO.19.00048. doi:10.1200/PO.19.00048

144. Whitaker D, Henderson DW, Shilkin KB. The concept of mesothelioma in situ: implications for diagnosis and histogenesis. *Semin Diagn Pathol*. 1992;9(2):151–161.

145. Churg A, Hwang H, Tan L, et al. Malignant mesothelioma in situ. *Histopathology*. 2018;72(6):1033–1038. doi:10.1111/his.13468

146. Churg A, Galateau-Salle F, Roden AC, et al. Malignant mesothelioma in situ: morphologic features and clinical outcome. *Mod Pathol*. 2020;33(2):297–302. doi:10.1038/s41379-019-0347-0

147. Dacic S, Roy S, Lyons MA, von der Thusen JH, Galateau-Salle F, Churg A. Whole exome sequencing reveals BAP1 somatic abnormalities in mesothelioma in situ. *Lung Cancer*. 2020;149:1–4. doi:10.1016/j.lungcan.2020.09.002

148. Churg A, Galateau-Salle F. Well differentiated papillary mesothelial tumor: a new name and new problems. *Mod Pathol*. 2022;35(10):1327–1333. doi:10.1038/s41379-022-01082-y

149. Klebe S, Nakatani Y, Dobra K, et al. The concept of mesothelioma in situ, with consideration of its potential impact on cytology diagnosis. *Pathology*. 2021;53(4):446–453. doi:10.1016/j.pathol.2020.12.005

150. Kobayashi Y, Yasuhara Y, Arai H, Honda M, Hiramatsu M, Goya S. Mesothelioma in situ of the spermatic cord arising from a patent processus vaginalis: a case report. *Urol J*. 2020;17(6):671–673. doi:10.22037/uj.v16i7.5421

151. MacLean A, Churg A, Johnson ST. Bilateral pleural mesothelioma in situ and peritoneal mesothelioma in situ associated with BAP1 germline mutation: a case report. *JTO Clin Res Rep*. 2022;3(8):100356. doi:10.1016/j.jtocrr.2022.100356

152. Fukasawa N, Agemi Y, Shiba A, et al. A case of slowly progressive malignant pericardial mesothelioma suggesting the involvement of BAP1 loss. *Respirol Case Rep*. 2022;10(9):e01004. doi:10.1002/rcr2.1004

153. Hidaka K, Takeda T, Kinoshita Y, et al. Development of mesothelioma in situ and its progression to invasive disease observed in a patient with uncontrolled pleural effusions for 15 years. *Pathol Int*. 2020;70(12):1009–1014. doi:10.1111/pin.13021

154. Hjerpe A, Ascoli V, Bedrossian C, et al. Guidelines for cytopathologic diagnosis of epithelioid and mixed type malignant mesothelioma: complementary statement from the International Mesothelioma Interest Group, also endorsed by the International Academy of Cytology and the Papanicolaou Society of Cytopathology. *Cytojournal*. 2015;12:26. doi:10.4103/1742-6413.170726

155. Whitaker D. The cytology of malignant mesothelioma. *Cytopathology*. 2000;11(3):139–151. doi:10.1046/j.1365-2303.2000.00247.x

156. Whitaker D, Shilkin KB. Diagnosis of pleural malignant mesothelioma in life–a practical approach. *J Pathol*. 1984;143(3):147–175. doi:10.1002/path.1711430303

157. Henderson DW, Reid G, Kao SC, van Zandwijk N, Klebe S. Challenges and controversies in the diagnosis of mesothelioma: part 1—cytology-only diagnosis, biopsies, immunohistochemistry, discrimination between mesothelioma

and reactive mesothelial hyperplasia, and biomarkers. *J Clin Pathol*. 2013;66(10):847–853. doi:10.1136/jclinpath-2012-201303

158. Chevrier M, Monaco SE, Jerome JA, Galateau-Salle F, Churg A, Dacic S. Testing for BAP1 loss and CDKN2A/p16 homozygous deletion improves the accurate diagnosis of mesothelial proliferations in effusion cytology. *Cancer Cytopathol*. 2020;128(12):939–947. doi:10.1002/cncy.22326

159. Hiroshima K, Wu D, Hasegawa M, et al. Cytologic differential diagnosis of malignant mesothelioma and reactive mesothelial cells with FISH analysis of p16. *Diagn Cytopathol*. 2016;44(7):591–598. doi:10.1002/dc.23490

160. Wu HH, Jones KJ, Cramer HM. Immunocytochemistry performed on the cell-transferred direct smears of the fine-needle aspirates: a comparison study with the corresponding formalin-fixed paraffin-embedded tissue. *Am J Clin Pathol*. 2013;139(6):754–758. doi:10.1309/AJCP8O7VIGSIXIVS

161. Hiroshima K, Wu D, Hamakawa S, et al. HEG1, BAP1, and MTAP are useful in cytologic diagnosis of malignant mesothelioma with effusion. *Diagn Cytopathol*. 2021;49(5):622–632. doi:10.1002/dc.24475

162. Berg KB, Churg AM, Cheung S, Dacic S. Usefulness of methylthioadenosine phosphorylase and BRCA-associated protein 1 immunohistochemistry in the diagnosis of malignant mesothelioma in effusion cytology specimens. *Cancer Cytopathol*. 2020;128(2):126–132. doi:10.1002/cncy.22221

163. Girolami I, Lucenteforte E, Eccher A, et al. Evidence-based diagnostic performance of novel biomarkers for the diagnosis of malignant mesothelioma in effusion cytology. *Cancer Cytopathol*. 2022;130(2):96–109. doi:10.1002/cncy.22509

164. Sa-Ngiamwibool P, Hamasaki M, Kinoshita Y, et al. Usefulness of NF2 hemizygous loss detected by fluorescence in situ hybridization in diagnosing pleural mesothelioma in tissue and cytology material: a multi-institutional study. *Lung Cancer*. 2022;175:27–35. doi:10.1016/j.lungcan.2022.11.013

165. Segal A, Sterrett GF, Frost FA, et al. A diagnosis of malignant pleural mesothelioma can be made by effusion cytology: results of a 20 year audit. *Pathology*. 2013;45(1):44–48. doi:10.1097/PAT.0b013e32835bc848

166. Louw A, van Vliet C, Peverall J, et al. Analysis of early pleural fluid samples in patients with mesothelioma: a case series exploration of morphology, BAP1, and CDKN2A status with implications for the concept of mesothelioma in situ in cytology. *Cancer Cytopathol*. 2022;130(5):352–362. doi:10.1002/cncy.22548

167. Nizri E, Baratti D, Guaglio M, et al. Multicystic mesothelioma: operative and long-term outcomes with cytoreductive surgery and hyperthermic intra peritoneal chemotherapy. *Eur J Surg Oncol*. 2018;44(7):1100–1104. doi:10.1016/j.ejso.2018.03.004

168. Karpathiou G, Casteillo F, Dridi M, Peoc'h M. Mesothelial cysts. *Am J Clin Pathol*. 2021;155(6):853–862. doi:10.1093/ajcp/aqaa189

169. Shinozaki-Ushiku A, Ushiku T, Morita S, Anraku M, Nakajima J, Fukayama M. Diagnostic utility of BAP1 and EZH2 expression in malignant mesothelioma. *Histopathology*. 2017;70(5):722–733. doi:10.1111/his.13123

170. Malpica A, Sant'Ambrogio S, Deavers MT, Silva EG. Well-differentiated papillary mesothelioma of the female peritoneum: a clinicopathologic study of 26 cases. *Am J Surg Pathol*. 2012;36(1):117–127. doi:10.1097/PAS.0b013e3182354a79

171. Sun M, Zhao L, Weng Lao I, Yu L, Wang J. Well-differentiated papillary mesothelioma: a 17-year single institution experience with a series of 75 cases. *Ann Diagn Pathol*. 2019;38:43–50. doi:10.1016/j.anndiagpath.2018.10.012

172. Churg A, Allen T, Borczuk AC, et al. Well-differentiated papillary mesothelioma with invasive foci. *Am J Surg Pathol*. 2014;38(7):990–998. doi:10.1097/PAS.0000000000000200

173. Stevers M, Rabban JT, Garg K, et al. Well-differentiated papillary mesothelioma of the peritoneum is genetically defined by mutually exclusive mutations in TRAF7 and CDC42. *Mod Pathol*. 2019;32(1):88–99. doi:10.1038/s41379-018-0127-2

174. Shrestha R, Nabavi N, Volik S, et al. Well-differentiated papillary mesothelioma of the peritoneum is genetically distinct from malignant mesothelioma. *Cancers*. 2020;12(6). doi:10.3390/cancers12061568

175. Xing D, Banet N, Sharma R, Vang R, Ronnett BM, Illei PB. Aberrant Pax-8 expression in well-differentiated papillary mesothelioma and malignant mesothelioma of the peritoneum: a clinicopathologic study. *Hum Pathol*. 2018;72:160–166. doi:10.1016/j.humpath.2017.10.036

176. Lee HE, Molina JR, Sukov WR, Roden AC, Yi ES. BAP1 loss is unusual in well-differentiated papillary mesothelioma and may predict development of malignant mesothelioma. *Hum Pathol*. 2018;79:168–176. doi:10.1016/j.humpath.2018.05.001

177. Karpathiou G, Hiroshima K, Peoc'h M. Adenomatoid tumor: a review of pathology with focus on unusual presentations and sites, histogenesis, differential diagnosis, and molecular and clinical aspects with a historic overview of its description. *Adv Anat Pathol*. 2020;27(6):394–407. doi:10.1097/PAP.0000000000000278

178. Hissong E, Graham RP, Wen KW, Alpert L, Shi J, Lamps LW. Adenomatoid tumours of the gastrointestinal tract - a case-series and review of the literature. *Histopathology*. 2022;80(2):348–359. doi:10.1111/his.14553

179. Itami H, Fujii T, Nakai T, et al. TRAF7 mutations and immunohistochemical study of uterine adenomatoid tumor compared with malignant mesothelioma. *Hum Pathol*. 2021;111:59–66. doi:10.1016/j.humpath.2021.02.007

180. Churg A, Le Stang N, Dacic S, et al. Solid papillary mesothelial tumor. *Mod Pathol*. 2022;35(1):69–76. doi:10.1038/s41379-021-00899-3